

IMAGE EVALUATION TEST TARGET (MT-3)



Photographic Sciences Corporation

23 WEST MAIN STREET WEBSTER, N.Y. 14580 (716) 872-4503 STATE OF THE STATE

Re Res

CIHM/ICMH Microfiche Series. CIHM/ICMH Collection de microfiches.



Canadian Institute for Historical Microreproductions / Institut canadien de microreproductions historiques



(C) 1985

Technical and Bibliographic Notes/Notes techniques at bibliographiques

The Institute has attempted to obtain the best original copy available for filming. Features of this copy which may be bibliographically unique, which may alter any of the images in the reproduction, or which may significantly change the usual method of filming, are checked below.					qu de po un mo	L'Institut a microfilmé le meilleur exemplaire qu'il lui a été possible de se procurer. Les détails de cet exemplaire qui sont peut-être uniques du point de vue bibliographique, qui peuvent modifier une image reproduite, ou qui peuvent exiger une modification dans la méthode normale de filmage sont indiqués ci-dessous.											
	Coloured cove Couverture de								Color Page:								
	Covers damage Couverture end		•]	Page:				es .				
	Covers restore Couverture res]	Page:								
	Cover title mis Le titre de cou	_	anque				V]	Page:								5
	Coloured maps/ Cartes géographiques en couleur]	Pages detached/ Pages détachées									
	Coloured ink (i.e. other than blue or black)/ Encre de couleur (i.e. autre que bleue ou noire)				V]	Showthrough/ Transparence										
	Coloured plate Planches et/ou								ileuD ileuD		•			essio	ın		
V	Bound with other meterial/ Relié evec d'autres documents]	Includes supplementary material/ Comprend du matériel supplémentaire											
	Tight binding may cause shadows or distortion along interior margin/ La re liure serrée peut causer de l'ombre ou de la distortion le long de la marge intérieure]	Only edition available/ Seule édition disponible Pages wholly or partially obscured by errata									
	Blank leaves added during restoration may appear within the text. Whenever possible, these have been omitted from filming/ Il se peut que certaines pages blanches ajoutées lors d'une restauration apparaissent dans le texte, mais, lorsque cela était possible, ces pages n'ont pas été filmées.						slips, tissues, etc., have been refilmed tensure the best possible image/ Les pages totalement ou partiellement obscurcies par un feuillet d'errata, une petc., ont été filmées à nouveau de façon obtenir la meilleure image possible.						pelure				
	Additional con Commentaires		entaires:														
	item is filmed a ocument est file																
10X		14X		18X			22X				26X				30 X		
						1											

20X

24X

28X

32X

12X

16X

The copy filmed here has been reproduced thanks to the generosity of:

Medical Library McGill University Montreal

The images appearing here are the best quality possible considering the condition and legibility of the original copy and in keeping with the filming contract specifications.

Original copies in printed paper covers are filmed beginning with the front cover and ending on the lest page with a printed or illustrated impression, or the back cover when appropriate. All other original copies are filmed beginning on the first page with a printed or illustrated impression, and ending on the lest page with a printed or illustrated impression.

The last recorded frame on each microfiche shall contain the symbol → (meaning "CONTINUED"), or the symbol ▼ (meaning "END"), whichever applies.

Maps, plates, charts, etc., may be filmed at different reduction ratios. Those too large to be entirely included in one exposure are filmed beginning in the upper left hand corner, left to right and top to bottom, as many frames as required. The following diagrams illustrate the method:

L'exemplaire filmé fut reproduit grâce à la générosité de:

Medical Library McGill University Montreal

Les images suivantes ont été reproduites avec le plus grand soin, compte tenu de la condition et de la netteté de l'exemplaire filmé, et en conformité avec les conditions du contrat de filmage.

Les exemplaires originaux dont la couverture en papier est imprimée sont filmés en commençant par le premier plat et en terminant soit par la dernière page qui comporte une empreinte d'impression ou d'illustration, soit par le second plat, selon le cas. Tous les autres exemplaires originaux sont filmés en commençant par la première page qui comporte une empreinte d'impression ou d'illustration et en terminant par la dernière page qui comporte une telle empreinte.

Un des symboles suivants apparaîtra sur la dernière image de chaque microfiche, selon le cas: le symbole → signifie "A SUIVRE", le symbole ▼ signifie "FIN".

Les cartes, planches, tableaux, etc., peuvent être filmés à des taux de réduction différents. Lorsque le document est trop grand pour être reproduit en un seul cliché, il est filmé à partir de l'angle supérieur gauche, de gauche à droite, et de haut en bas, en prenant le nombre d'images nécessaire. Les diagrammes suivants illustrent la méthode.

1	2	3			

1	
2	
3	

1	2	3			
4	5	6			

rrata o

elure.

ils

Нu

ine age

difier

32 Y



Reprinted from the Journal of Curaneous and Genito-Urinary Diseases, for April, 1893.

REMARKABLE CASE OF CIRCULAR CONSTRUCTION OF THE PENIS IN A BOY, PRODUCING A CONDITION OF ELEPHANTIASIS.

BY

FRANCIS J. SHEPHERD, M.D., C.M.

Surgeon to the Montreal General Hospital, etc.

THE following case is of sufficient rarity and interest to be placed on record.

Gustave R., æt 15, was admitted into the wards of the Montreal General Hospital on September 2d, 1892, suffering from an enormous enlargement of penis and a urethral fistula. His history taken from the case book is as follows: "At the age of three years had a fall which caused laceration of the under surface of the penis. The urethra was ruptured and the wound took some time to heal. Ever since a accident the boy has passed his water through the torn portion of the urethra which is about one inch from the root of the penis. His parents say that for some years the dorsum of the organ remained quite normal in appearance but later on the scar tissue about the old wound on the under surface began to grow and gradually encircled the penis causing at the same time an enlargement in its anterior part. During the past year this enlargement has increased much more rapidly and a deep furrow is now produced by the constricting band which gives the penis the appearance of hanging by a thin pedicle."

When I saw him first his penis presented a remarkable condition. The root was normal in size for about an inch, then came a deep furrow with cicatricial tissue at the bottom, this caused a great diminution of the circumference at this point and formed a pedicle by which hung an enormously enlarged and altered penis. There was, in fact, a condition of elephantiasis, the prepuce being especially enlarged. It looked as if a string had been tied around the organ and had produced this effect.

(See cut.)

On passing a sound it was found that the urethra, anterior to the constriction was normal, the sound passed out in front of the cicatrix and could be made to enter the other end of the torn urethra with ease, about half an inch of the urethra being entirely wanting. Micturition was performed without difficulty and no trouble resulted. The boy says he had occasional erections, the large end, which hangs down from the narrow pedicle enlarges, but is quite independent of the root of the penis which tends to assume the erect position.

It is evident that in this case the enlargement of the penis is caused by the gradual growth of scar tissue at the site



of the old wound constricting the parts so as to interfere with the proper return of blood. No doubt, at the time of the accident, the cavernous bodies were broken or torn across as well as the spongy portion and urethra. As the anterior portion of penis could never be of any use and was decidedly not ornamental, amputation at the point of constriction was recommended and hopes were held out that the remaining inch of the penis which was normal might develop. This treatment was refused and the boy now occasionally attends as an out patient. It was suggested that the urethra be repaired by a plastic operation, but this course has little to recommend it considering the uselessness of the interior portion of the organ and the character of the tissues to be operated upon.

nterior to ont of the the torn being endifficulty onal erecw pedicle the penis

the penis

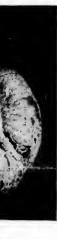

fere with the accias well as ortion of not ornas recomch of the nent was t patient. tic operaering the e charac-

