IMAGE EVALUATION TEST TARGET (MT-3)

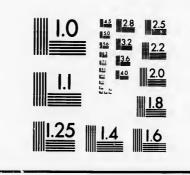

Photographic Sciences Corporation

23 WEST MAIN STREET WEBSTER, N.Y. 14580 (716) 872-4503

STATE OF THE PARTY OF THE PARTY

CIHM/ICMH Microfiche Series. CIHM/ICMH Collection de microfiches.



Canadian Institute for Historical Microreproductions / Institut canadien de microreproductions historiques



(C) 1986

Technical and Bibliographic Notes/Notes techniques et bibliographiques

origin copy whic repro	nal copy avalla which may be h may alter an iduction, or wi	tempted to obtain ble for filming. For bibliographically of the images in the images in the may significate the filming, are checked.	eatures of this / unique, In the antly change		qu'il de c poin une mod	lul a ét et exem t de vue image r Ification	é possible plaire qui blbliogra eproduite,	le meilleur de se proc sont peut-é phique, qui ou qui peu néthode no us.	urer. Les etre uniqui peuvent uvent exig	détails es du modifler er une
V	Coloured cove Couverture de						ed pages/ de couleur			
	Covers damag						damaged/ endomma			
		ed and/or lamina staurée et/ou pe						nd/or lami et/ou pell		
	Cover title mi Le titre de co	ssing/ uverture manque			V			d, stained s, tachetée		es
	Coloured map Cartes géogra	es/ aphiques en coule	our				detached/ détachées			
		(i.e. other than b eur (i.e. autre qu		re)			hrough/ parence			
		es and/or illustra ou illustrations en					y of print v é inégale d	/aries/ le l'impress	ion	
		ther material/ utres documents						nentary ma atériel supp		e
	along interior Lare liure seri	may cause shade margin/ ée peut causer d ong de la marge	e l'ombre ou d			Seule	dition avai édition dis		scured by	/ errata
	appear withir have been on Il se peut que lors d'une res	added during res the text. Whene nitted from filmin certaines pages tauration apparai cela était possib es.	ver possible, t ig/ blanches ajou issent dans le	tées texte,		slips, t ensure Les pa obscur etc., o	issues, etc the best p ges totaler cies par u nt été film	c., have bed possible im- ment ou pa n feuillet d' ées à nouv ure image p	en refilme age/ rtiellemer 'errata, ur eau de fa	d to it ie pelure
	Additional co Commentaire	mments:/ s supplémentaire	es:							
		at the reduction								
Ca d		ilmé au taux de ro 14X	eduction indiq 18X	ue ci-de	essous. 22X		26X		30X	
							4			
	12X	16X		20X		24X		28X		32X

20X

12X

16X

The copy filmed here has been reproduced thanks to the generosity of:

Medical Library McGill University Montreal

The images appearing here are the best quality possible considering the condition and legibility of the original copy and in keeping with the filming contract specifications.

Original copies in printed paper covers are filmed beginning with the front cover and ending on the last page with a printed or illustrated impression, or the back cover when appropriate. All other original copies are filmed beginning on the first page with a printed or liustrated impression, and ending on the lest page with a printed or Illustrated Impression.

The last recorded frame on each microfiche shall contain the symbol → (meaning "CONT!NUED"), or the symbol ▼ (meaning "END"), whichever sppiies.

Maps, plates, charts, etc., may be flimed at different reduction retice. Those too large to be entirely included in one exposura are filmed beginning in the upper left hand corner, left to right and top to bottom, as many frames as required. The following diagrams illustrate the method:

L'exemplaire filmé fut reproduit grâce à la générosité de!

Medical Library McGill University Montreal

Les images suivantes ont été reproduites svec le plus grand soin, compte tenu de la condition et de la netteté de l'exemplaire filmé, et en conformité evec les conditions du contrat de filmage.

Les exempiaires originaux dont le couverture en papier est imprimée sont filmés en commençant par le premier plet st en terminant soit par la dernière page qui comporte une empreinte d'impression ou d'illustration, soit par le second plat, selon le cas. Tous les autres exemplaires, origineux sont filmés en commençant per la première page qui comporte une empreinte d'impression ou d'illustration et en terminant par la dernière page qui comporte une telle empreinte.

Un des symboles suivants apparaîtra sur la dernière image de cheque microfiche, seion le cas: le symbole → signifie "A SUIVRE", le symbole ▼ signifie "FIN".

Les cartes, planches, tableaux, etc., peuvent être filmés à des taux de réduction différents. Lorsque le document est trop grand pour être-raproduit su un seui cliché, il est filmé à partir de l'angle supérieur gauche, de gauche à droite, et de haut en bas, en prenant le nombre d'images nécesseire. Les diagrammes suivants illuetrent le méthode.

1	2	3

1	
2	
3	

1	2	3
4	5	6

pelure,

errata to

8

tails

s du

r une

Image

odifier

32X

Ra

Gardner, W.

A RARE FORM OF PYOSALPINX COMPLICATING UTERINE MYOMA.

ву

WILLIAM GARDNER, M.D.,

Professor of Gynæcology, McGill University, and Gynæcologist to the Royal Victoria Hospital, Montreal.

AND

MAUDE E. ABBOTT, M.D.,

Assistant Curator to the Medical Museum, McGill University.

(Reprinted from the Montreal Medical Journal, January, 190).





A RARE FORM OF PYOSALPINX COMPLICATING UTERINE MYOMA.

BY

WILLIAM GARDNER, M.D.,

Professor of Gynæcology, McGill University, and Gynæcologist to the Royal Victoria Hospital, Montreal.

AND

MAUDE E. ABBOTT, B.A., M.D.,

Assistant Curator of the Medical Museum, McGill University.

The patient, et. 44, had been married 13 years and a widow for nine months; never pregnant. Menstruation first appeared at the age of 14, and until marriage was scanty and painful, but during the whole of her married life profuse. In recent years there had been irregular hæmorrhages. She noticed abdominal enlargement soon after marriage. Increase had been slow; there had been for years tolerably constant pelvic pain and reflex neuralgia of the head and neck.

Examination revealed a tolerably fat abdominal wall, distended by a globular, smooth, insensitive, slightly movable tumour of the size of a two-year old child's head. The vaginal orifice and whole canal were so narrowed as barely to admit the index finger; its walls were rough, apparently cicatricial, tender, and bleeding slightly from touch of the examining finger. The uterine tumour was an ordinary interstitial myoma.

The main interest of the case consists in the condition of the Fallopian tubes, as illustrated by the accompanying photographs, showing the oval-shaped expansion without any adhesion to surrounding organs or structures. The patient made a good recovery.

Of the numerous cases of diseased Fallopian tubes which have come under my notice, I remember but one of pyosalpinx without adhesions. In this case both tubes were distended with pus, and the condition was pronounced by Dr. Wyatt Johnston to be tuberculous. The association of pyosalpinx with uterine myoma is at all times rare. Statistics from the experience of Dr. A. Martin are given by Dr. Maude Abbott in the detailed description of the specimen appended.

Specimen consisting of intramural uterine myoma with double pysalpynx.

The tumour is situated in the anterior wall of the uterus and separated from its cavity by a thin layer of muscular tissue. The uterus is much enlarged, its cavity measuring 10 cc. in depth and the posterior wall

23.5 mm. in thickness. Weight of tumour with nterus is 1230 grammes;

microscopically it is a simple myoma.

The interest of the case lies in the condition of the Fallopian tubes. They are much thickened in the first part of their course and are dilated at their outer extremity into large oval tumours from the distal end of which the fimbriæ float free. On section, these tumours are seen to consist of a single thin walled cavity filled with thick greyish yellow pasty material—apparently inspissated pus—microscopically masses of granular debris, fat granules and globules, fatty and cholesterin crystals. On the right side, the tumour is much larger than on the left, and the undilated tube is thicker and shorter. The serous surfaces of both tubes are everywhere free from adhesions.

Sections from the cyst wall, from the aterine end of the tube, and from that part of it near the tumour were examined microscopically.

The wall of the cavity is thin and leathery and has a smooth inner surface. Microscopically it consists of a thin layer of muscular tissue lined by a laminated, almost homogenous matter, probably derived from the cyst contents. The mucosa and submucosa have entirely dis-

appeared.

The uterine extremity of the tube shows catarrhal inflammation. The epithelium was almost entirely eroded and the submucosa infiltrated with small cells. Patches of small celled infiltration are scattered through the muscular coat. No giant cells or distinct evidence of tuberculosis were seen. The muscular coat was greatly hypertrophied, chiefly on the upper side of the tube, in a peculiarly centric manner, so that the lumen lies about one-fourth of the diameter above the lower surface. On staining for bacteria, none were seen, but the peculiar round bodies known as blastomycetes were apparent, staining with earbol-fuchsin. Near the mucosa the signs of inflammation were very slight; the lumen was much smaller than the uterine end, though still patent.

Interesting points in this specimen are :--

(1) The existence of pyosalpynx without any signs of inflammation of the surrounding parts, as shown by absence of adhesions, and the absence of any retraction of the fimbriæ, common in inflammatory conditions of the tube.

(2) The combination of pyosalpynx with myoma. This is rare. Martin, of Berlin, in an analysis of 287 cases of tubal disease operated

on by him found it three times.

(3) A minor point is the curious excentric hypertrophy of the tube. This is said to be a fairly common consequence of tubal stenosis beyond the point of hypertrophy.



