

IMAGE EVALUATION TEST TARGET (MT-3)

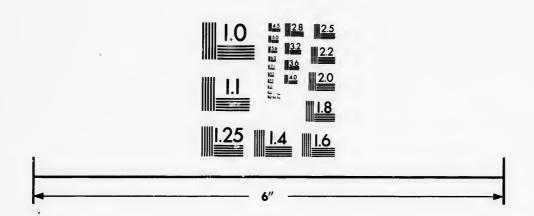

Photographic Sciences Corporation

23 WEST MAIN STREET WEBSTER, N.Y. 14580 (716) 872-4503

CIHM/ICMH Microfiche Series.

CIHM/ICMH Collection de microfiches.



Canadian Institute for Historical Microreproductions / Institut canadien de microreproductions historiques



(C) 1986

Technical and Bibliographic Notes/Notes techniques et bibliographiques

	12X	16X	20X		24X		28X		32X
	tem is filmed at th ocument est filmé a 14X	au taux de réc				26X		30X	
	Additional comme Commentaires sur		:						
	Blank leaves added during restoration may appear within the text. Whenever possible, these have been omitted from filming/ Il se peut que certaines pages blanches ajoutées lors d'une restauration apparaissent dans le texte, mais, lorsque cela était possible, ces pages n'ont pas été filmées.			i e,	Pages wholly or partially obscured by errata slips, tissues, etc., have been refilmed to ensure the best possible image/ Les pages totalement ou partiellement obscurcies par un feuillet d'errata, une pelure etc., ont été filmées à nouveau de façon à obtenir la meilleure image possible.				
	Tight binding may cause shadows or distortion along interior margin/ Lare liura serrée peut causer de l'ombre ou de la				Only edition available/ Seule édition disponible				
V	Bound with other material/ Relié avec d'autres documents				Includes supplementary material/ Comprend du matériel supplémentaire				
	Coloured plates ar Planches et/ou illu				_	of print va inégale de	aries/ e l'impres:	sion	
	Coloured ink (i.e. Encre de couleur (V	Showth Transpa				
	Coloured maps/ Cartes géographic	ques en coule	шг			etached/ étachées			
	Cover title missing Le titre de couver			V	Pages d Pages d	iscoloure écolorées	d, stained , tachetée	or foxed s ou piqu	/ uées
	Covers restored a Couverture restau						nd/or lam et/ou pel		
	Covers damaged/ Couverture endor					amaged/ ndommag	jées		
\checkmark	Coloured covers/ Couverture de co	uleur				d pages/ le couleur			
origi copy which repre	Institute has attem nal copy available which may be bib the may alter any of oduction, or which usual method of file	for filming. For filming, For filming for filming from the filming for filming from the filming for filming from the filming. For filming, Fo	eatures of this inique, in the antly change	qu' de poi une mo	istitut a m il lui a été cet exemp nt de vue e image re dification et indiqués	possible plaire qui : bibliogras produite, dans la m	de se proc sont peut phique, qu ou qui pe néthode n	curer. Les être unic li peuven luvent ex	s détails ques du et modifie iger une

The copy filmed here has been reproduced thenks to the generosity of:

Medical Library McGill University Montreal

The images appearing here are the best quality possible considering the condition and legibility of the original copy and in keeping with the filming contract specifications.

Original copies in printed paper covers are filmed beginning with the front cover and ending on the last page with a printed or illustrated impression, or the beck cover when appropriate. All other original copies are filmed beginning on the first page with e printed or illustrated impression, and ending on the last page with a printed or illustrated impression.

The last recorded frame on each microfiche shall contain the symbol → (meaning "CONTINUED"), or the symbol ▼ (meaning "END"), whichever applies.

Maps, plates, cherts, etc., mey be filmed at different reduction ratios. Those too lerge to be entirely included in one exposure ere filmed beginning in the upper left hend corner, left to right and top to bottom, es many frames as required. The following diagrams illustrate the mathod:

L'exemplaire filmé fut reproduit grâce à la générosité de:

Medical Library McGill University Montreal

Les images suivantes ont été reproduites avec le plus grand soin, compte tenu de la condition et de la netteté de l'exemplaire filmé, et en conformité avec les conditions du contrat de filmage.

Les exemplaires origineux dont le couverture en papler est imprimée sont filmés en commençant par le premier plat et en terminant soit par la dernière page qui comporte une empreinte d'impression ou d'illustration, soit par le second plat, selon le cas. Tous les autres exemplaires originaux sont filmés en commençant par la première pege qui comporte une empreinte d'impression ou d'illustration et en terminant par la dernière page qui comporte une taile empreinte.

Un des symboles suivarits apperaîtra sur la dernière image de chaque microfiche, selon le cas: le symbole → signifie "A SUIVRE", le symbole ▼ signifie "FIN".

Les cartes, planches, tableaux, etc., peuvent êtra filmés à des taux de réduction différents.
Lorsque le document est trop grand pour êtra reproduit en un seul cliché, il est filmé à partir de l'angle supérieur gauche, de gauche à droite, et de haut en bes, en prenant le nombre d'imeges nécessaire. Les diagrammes suivants illuetrent le méthoda.

1 2	3
-----	---

1
2
3

1	2	3
4	5	6

errata to

étails

s du

r une

Image

nodifier

pelure, n à

2004

32X





NOVEMBER, 1899

SOME REMARKS ON THE SYMPTOMS OF BRONCHOCELE AND THE RESULTS OF OPERATIVE TREATMENT.

BY FRANCIS J. SHEPHERD, M.D., OF MONTREAL,

Professor of Anatomy and Lecturer on Operative Surgery, McGill University; Senior Surgeon to the Montreal General Hospital.



SC

all sid this control be flu ria rhat In the ch pe ioo to jec grapa of

SOME REMARKS ON THE SYMPTOMS OF BRON-CHOCELE AND THE RESULTS OF OPER-ATIVE TREATMENT.¹

By FRANCIS J. SHEPHERD, M.D.,

OF MONTREAL,

PROFESSOR OF ANATOMY AND LECTURER ON OPERATIVE SURGERY, M'GILL UNIVERSITY; SENIOR SURGEON TO THE MONTREAL GENERAL HOSPITAL.

SIMPLE goitre usually commences as a small kernel-like mass in one or other of the lobes of the thyroid and gradually increases in size as the years go on. Sometimes both sides of the gland are affected and also the isthmus, but in this country, at any rate, the unilateral variety is the most common. This form is usually encysted, and the cysts may be multiple or single, and may contain clear or blood-stained fluid, or the contents may be solid or semisolid colloid material. A cyst which has suddenly become larger from hæmorrhage very often, when it is tense, simulates a solid growth. In addition to these two forms of goitre we have cases where the gland is uniformly enlarged,—the interstitial or parenchymatous form. This kind is seen chiefly in young girls, especially at the time of puberty, and generally disappears in a few months; it increases markedly before the menstrual periods, and is often, when not of the soft, vascular variety, benefited by the administration of thyroid extract and iodides. In all these forms of goitre the general health is apt to be affected, the patients are more or less nervous, are subject to breathlessness on exertion, owing to pressure of the growth on the trachea and sometimes tachycardia; in fact, patients having the encysted solid forms are subjects of a kind of pseudo-Graves's disease, produced by the growth.

¹ Address delivered before the Montreal Medico-Chirurgical Society, June, 1899.

relief afforded by removal of the growth is often very marked, as the following case illustrates:

Mrs. H., widow, aged thirty-five, a telegraph-operator, consulted me December, 1894; is a delicate, highly nervous woman, with some exophthalmos; has had enlargement of her neck since childhood. "Seven years ago the growth suddenly enlarged, but the enlargement disappeared temporarily on application of an ointment. This increase was accompanied by palpitation of the heart and great nervous excitability; from that time the gland slowly enlarged, until last summer, when it grew much more rapidly. Of late she has had frequent attacks of tachycardia and is very nervous, so much so that she had to give up her occupation. She has great difficulty in breathing, especially when she has to exert herself. In this case the left lobe is the larger, but both lobes extend from the hyoid bone to the clavicle. The growth seems to consist of a number of cysts, fluid and solid." Operation was performed, and the patient got rapidly well; all nervousness and tachycardia disappeared, her eyes became normal, and she was able to resume her work.

I have many such cases in my note-book. Here we have symptoms produced by increase of thyroid tissue of the nature of Graves's disease, and perhaps pressure also has something to do with it. I have quite recently operated on a case sent me by Dr. Birkett, where pressure from enlargement of the right lobe of the thyroid caused contraction of the pupil on that side and well-marked ptosis. Operation in this case is too recent to state results, but when I last saw her, ten days after the operation, the ptosis was certainly less marked.

The symptoms of Graves's disease are familiar; the highly nervous, excitable individual, with prominent eyes, enlarged, soft, vascular thyroid, rapid pulse, tremors, and often pyrexia,—symptoms which may be produced by taking thyroid internally. Such cases are exactly the opposite of myxœdema, due to absence or loss of thyroid tissue. Here the patient is dull, sleepy, has a stupid expression of face, low pulse and body temperature, dry, thick skin, with loss of hair. The patient sits about stupidly idle and sleeping most of the day. One disease is the exact opposite of the other, the for-

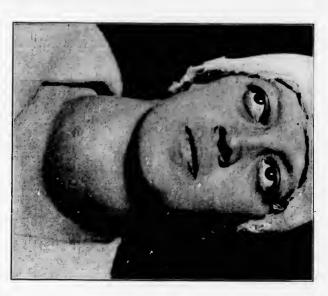

A case of solid colloid cyst, with symptoms of Graves's disease.

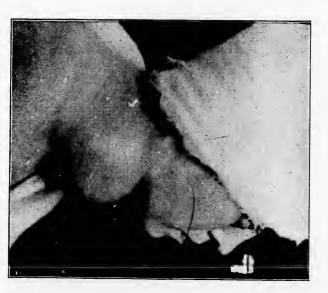

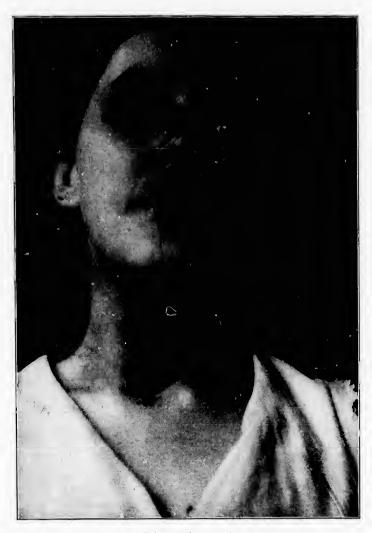

Colloid cyst after operation.

mer due to too much thyroid and the latter to too little. The exactly opposite conditions in these two diseases seem to me to prove the theory that too much thyroid is the cause of all that group of symptoms called exophthalmic goitre or Graves's disease, and in the cases I have seen of Graves's disease, which commenced with enlargement of the thyroid, the severity of the symptoms increased pari passu with the continued enlargement of the gland. This tends to prove the theory that increase of thyroid tissue is followed by symptoms of Graves's disease, and when the increased tissue is removed, the patient's health, in many cases, returns to normal, the symptoms of Graves's disease gradually disappearing. The following case illustrates this:

Miss L., aged twenty, sent me by Dr. Cornell, of Brockville, Ontario, first noticed enlargement of the thyroid some years ago. Both sides were enlarged and the gland continued enlarging. A short time after the enlargement, nervous symptoms developed, such as tachycardia and tremors. These increased in severity so that on the slightest exertion her pulse was almost uncountable. Then came exophthalmos, with persistent pyrexia, and œdema of the lower extremities; there was also great difficulty in breathing, especially on exertion. When I saw her, in 1896, she was a pale, anæmic girl, very thin, with exophthalmos and a rapid pulse,-140 to 200. She was excessively nervous, had tremors, some fever, and ædema of the lower extremities. Both lobes of the gland were considerably enlarged; the enlargement, whilst on both sides, was not the usual vascular, spongy enlargement of Graves's disease, but seemed to be made up of a separate solid cyst in each lobe. I advised operation, which was performed November 18, 1806. I enucleated from each lobe, by separate incisions, a solid cyst, the size of a small orange, full of colloid matter. The patient rapidly recovered from the operation, and was sent home in about ten days much better. I had a letter from her doctor May 18, 1899, in which he says: "I am pleased to tell you she is in excellent health; the respiratory trouble is of the past; the exophthalmos, the tachycardia, the anæmia and pyrexia are no more present, and she is perfectly well."

In other cases, although the symptoms may not be marked, the relief from operation is almost as great.

Jennie R., aged twenty-four, has had, since she was fifteen years old, enlargement of the thyroid. It commenced as a small, round growth in the right side, and gradually grew to its present size. For some years, owing to tachycardia and breathlessness, she has not been able to walk any distance or to go upstairs; for some years has had exophthalmos. When I saw her, early in January of this year, she was an anæmic girl with prominent eyes, a very nervous manner, and rapid pulse. She had a very large swelling, which was round and smooth, extending from the sternum to the hyoid bone, and this swelling went under the sterno-mastoid. It was not fluctuating, soft, and did not appear to be vascular. I looked upon the case as one of large colloid cyst, and recommended operation. This was performed January 27, 1899, and the tumor, as expected, turned out to be a colloid cyst. Hæmorrhage was quite free, and a number of ligatures had to be applied, the superior thyroid being ligated. Recovery was complicated by a continuous high temperature (104° F.) and a very rapid pulse (180-200), following immediately on the operation. The discharges from the wound were tested and found perfectly sterile. It was supposed that this was a case of the so-called thyroid intoxication, which has been described by several writers. giving free vent to the discharges from the wound, which were thin and watery, the temperature and pulse rapidly subsided, and the patient recovered completely. I heard from her on the 15th May. She says, "I have begun to feel like a different person, and just wonder how I ever put in such a miserable existence as I did the last five years. You would scarcely recognize me as the same person. My heart does not palpitate as it did before the operation."

I think these cases sufficiently prove that increase of thyroid tissue can produce a group of symptoms very much resembling Graves's disease. Now, these symptoms, in my experience, only come on in encysted cases with solid cysts. In cysts with fluid contents I have never seen them, so pressure can be but a small factor in the production of these symptoms.

In cases of true Graves's disease the improvement after operation is not so great. During the past four or five years I have operated on several cases, removing one-half of the enlarged thyroid. Although in these cases there has been

improvement, still it is not so rapid or so marked as in those cases where the disease in the gland is localized. In one of my recent cases, operated on in February last, the patient had all the chief symptoms of Graves's disease, such as tremors, tachycardia, pyrexia, etc., and a very large vascular thyroid. Operation relieved and her general health was much improved, but she writes me (May 23) that the nervousness still continues, though the tachycardia and exophthalmos are much better, and the remaining half of the gland is much smaller. In cases of true Graves's disease operation is not without danger. It seems that the danger is chiefly due to the anæsthetic; so much is this so that Kocher has given up general anæsthesia in these cases and resorts to local anæsthesia by cocaine. Even with local anæsthesia the operation is a dangerous one, and of Kocher's last fifteen cases of operation in Graves's disease two died.

It is my custom to advise operation in all rapidly growing goitres, especially if they be tumors of the solid form. If there be dyspnœa, the operation is urgently needed, but even if there be no dyspnœa, it is well to advise removal of those which are of recent formation and rapidly increasing in size, so that the serious train of symptoms which is characteristic of Graves's disease may be avoided.

Operative Procedures.—It is always well to be guided by the kind of case in choosing the form of operation. In the simple cystic case, where the cysts are large and not more than one or two in number, I invariably enucleate by the method I have described before (Annals of Surgery, Vol. xxii, p. 289), a simple incision over the cyst through skin and muscles down to the gland, tying the anterior jugular, if it be seen. When the gland is reached it is incised down to the bluish-white capsule of the cyst. The recognition of this capsule is most important, and when reached the cyst can be easily turned out. It has been my practice to open the cyst and evacuate its contents, so that it then can be pulled out of a small opening, and any vessels which bleed can be easily seized, as they are torn in separating the cyst. In some cases

of adherent cyst the separation is very difficult, but in fluid cysts the vascularity is not so great, nor is there so an't to be an adherent capsule. In the solid, colloid, encysted growths the enucleation is more difficult, owing to the greater vascularity. It is important here to get into the proper capsule, preferably the deeper one, for the superficial one is often covered with the ramifications of blood-vessels. Even in these cases before enucleating I open the tumor and remove some of its contents; where this is done the subsequent extraction is much less difficult. In diffuse cases or interstitial cases. and the true vascular thyroid of Graves's disease, in malignant disease, or where the cysts are multiple and small, or where the growth is very large, I prefer now to excise the gland. In Graves's and the interstitial cases only one lobe is excised. In these cases I make use of an incision down the inner border of the sterno-mastoid to near the upper border of the sternum, and then continue the incision transversely inward as far as necessary. Here the most important point is the free opening of the capsule of the gland. As soon as the capsule is divided the gland can be delivered, and the vessels tied without much difficulty. The superior thyroid artery should first be secured, then the gland thrown up and over to the opposite side. The inferior thyroid artery should be tied and not cut, and then the recurrent laryngeal nerve looked for and carefully separated. It runs up the posterior part of the gland; when the gland is enlarged it appears as if it entered it. The branches of the inferior thyroid artery with which it entwines should be cut near the gland, and also the veins which accompany these branches. I have cut the recurrent nerve once, and it was immediately sutured; the function has been partially recovered since.

The After-Treatment.—In the cases where enucleation has been performed there may be free oozing from the bed in which the cyst lay, and to prevent excessive oozing I pack this with strips of aseptic gauze, which I remove on the second day. In the cases where a portion of the gland has been removed a drain is inserted for twenty-four hours. The

wound is closed with horse-hair sutures and ordinary dry dressings applied. Usually the enucleation cases are discharged from hospital in a week or ten days.

The advantage of the enucleation method in suitable cases is the ease with which the operation is performed, the absence of risk of myxœdema, and the fact that the recurrent laryngeal nerve is never injured. The disadvantages are the chance of recurrence of the growth, and the tendency to oozing after operation; this oozing occasionally going on to secondary hæmorrhage. In nearly fifty cases of enucleation I have had recurrence in two,—in one on the opposite side, and in the other-a very small cyst-on the side that had previously been operated on. Both came to me, of their own accord, to have the cysts removed while they were small. Secondary hæmorrhage I have seen thrice,—once in a young man, who afterwards told me that he never had a tooth pulled without its bleeding for a week, and the other two were in women who had an apparent tendency to bleed. The blood oozed into the cavity which was left by the removal of the tumor, and only attracted notice when the breathing became difficult. In those cases the gauze had been removed too soon, for, after removal, on the second day there was a good deal of oozing. In such cases the gauze should have been replaced for another twenty-four hours.

Should secondary hæmorrhage occur, the wound should be laid open, the clots turned out, and the cavity firmly packed with sterile gauze. Swabbing out with tincture of the perchloride of iron, in the more severe cases, will arrest the hæmorrhage.

The cases I have seen, all recovered promptly, and the scar left did not appear to be any greater than that left after union by first intention.

I have seen many malignant cases, but have only operated on three. All subsequently died of recurrence of the disease in the lungs. Unless the tumor is removed very early there is little hope of permanent relief. In all the cases I have seen the gland had been enlarged for years before it took on a malignant action.

