



SU

0'

Pill

IMAGE EVALUATION TEST TARGET (MT-3)





Ŋ,

11 11 11

Photographic Sciences Corporation

23 WEST MAIN STREET WEBSTER, N.Y. 14580 (716) 872-4503

CIHM/ICMH Microfiche Series.

CIHM/ICMH Collection de microfiches.



Canadian Institute for Historical Microreproductions / Institut canadian de microreproductions historiques



. 8

Technical and Bibliographic Notes/Notes techniques et bibliographiques

The institute has attempted to obtain the best original copy evailable for filming. Features of this copy which may be bibliographically unique, which may elter any of the images in the reproduction, or which may significantly change the usual method of filming, are checked below.		L'institut a microfilmé le meilleur exemplaire qu'il lui a été possible de se procurer. Les détails de cet exemplaire qui sont peut-être uniques du point de vue bibliographique, qui peuvent modifier une image reproduite, ou qui peuvent exiger une modification dans la méthode normale de filmage sont indiqués ci-dessous.		
-	Coloured covers/	: <u> </u>	Coloured pages/	
	Couverture de couleur		Pages de couleur	
		N		
-	Covers damaged/		Pages damaged/	
	Couverture endommagée		Pages endommagées	· • .
·				
	Covers restored and/or laminated/		Pages restored and/or laminated/	
*	Couverture restaurée et/ou pelliculée		Pages restaurées et/ou pelliculées	
e e			200	
	Cover tit's missing/		Pages discoloured, stained or foxed/	
	Le titre du couverture manque		Pages décolorées, tachetées 60 piquées	
° — — — —	Coloured maps/		Pages detached/	
	Cartes géographiques en couleur		Pages détachées	
		1		
	Coloured ink (i.e. other than blue or black)/		Showthrough/	
	Encre de couleur (i.e. autre que bleue ou noire)	\leq	Transparence	
	Coloured plates and/or illustrations/		Quality of print varies/	
	Planches et/ou illustrations en couleur		Qualité inégale de l'impression	
	Bound with other material/	· · · ·	Includes supplementary material/	
	Relié avec d'autres documents		Comprend du matériel supplémentaire	
	Tight binding may cause shadows or distortion		Only edition available/	
	along interior margin/		Seule édition disponible	
	La reliure serrée peut causer de l'ombre ou de la			
	distorsion le long de la marge intérieure		Pages wholly or partially obscured by errata	
	<u>N.</u>		slips, tissues, etc., have been refilmed to	
	Blank leaves added during restoration may		ensure the best possible image/	
	appear within the text. Whenever possible, these		Les pages totalement ou partiellement	
	have been omitted from filming/ Il se peut que certaines pages blanches ajoutées		obscurcies per un feuillet d'errete, une pelure,	
	lors d'une restauration appareissent dans le texte,		etc., ont été filmées à nouveau de façon à obtenir la meilleure image possible.	
	mais, lorsque cela était possible, ces pages n'ont		obtenn iz menezie maye possiole.	
	pas été filmées.			
	e e			
	Additional comments:/			
	Commentaires supplémentaires;			
This	item is filmed at the reduction ratio checked below/			
	ocument est filmé au taux de réduction indiqué ci-de			

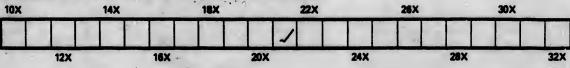

tails du odifier une mage

rrata 10

pelure, n à

32X

The copy filmed here has been reproduced thanks to the generosity of:

Medical Library McGill University Montreal

The images appearing here are the best quality possible considering the condition and legibility of the original copy and in keeping with the filming contract specifications.

Original copies in printed paper covers are filmed beginning with the front cover and ending on the last page with a printed or illustrated impression, or the back cover when appropriate. All other original copies are filmed beginning on the first page with a printed or illustrated impression, and ending on the last page with a printed or illustrated impression.

The last recorded frame on each microfiche shall contain the symbol \longrightarrow (meaning "CON-TINUED"), or the symbol ∇ (meaning "END"), whichever applies.

Maps, plates, charts, etc., may be filmed at different reduction ratios. Thuse too large to be entirely included in one exposure are filmed beginning in the upper left hand corner, left to right and top to bottom, as many frames as required. The following diagrams illustrate the method:



L'exemplaire filmé fut reproduit grâce à las générosité de: 1 6/

Medical Library McGill University Montreel

Les images suivantes ont été reproduites avec le plus grand soin, compte tenu de la condition et de la netteté de l'exemplaire filmé, et en conformité avec les conditions du contrat de filmage.

Les exempleires originaux dont la couverture en papier est imprimée sont filmés en commençant par le premier plat et en terminant soit par la dernière paga qui comporte une empreinte d'Impression ou d'Illustration, soit par le second plat, selon le cas. Tous les autres exempleires originaux sont filmés en commençant par la première page qui comporte une empreinte d'Impression ou d'Illustration et en terminant par la dernière page qui comporte une telle empreinte.

Un des symboles suivants apparaîtra sur la dernière image de chaque microfiche, selon le cas: le symbole —> signifie "A SUIVRE", le symbole V signifie "FIN".

Les cartes, planches, tableaux, etc., peuvent être filmés à des taux de réduction différents. Lorsque le document est trop grand pour être reproduit en un seul cliché, il est filmé à partir de l'angle supérieur gauche, de gauche à droite, et de haut en bas, en prenant le nombre d'imeges nécessaire. Les diagrammes suivants illustrent la méthode.



1	2	3	
4	5	6	

Ford, W.W.

Extracted from The American Journal of the Medical Sciences, October, 1900.

SARCOMA AND CIRRHOSIS OF THE LIVER.

BY W. W. FORD, M.D., FELLOW IN PATHOLOGY, M'GILL UNIVERSITY, MONTREAL. (From the Pathological Laboratory of the Montreal General Hospital.)

THE combination of carcinoma and cirrhosis of the liver was pointed out by Finley and Adami in the *Montreal Medical Journal*, April, 1895, when they reported a case which showed these two different pathological conditions. Their case was followed by a paper by Fussell and Kelly, of Philadelphia, read before the Association of American Physicians, in which two other cases of a similar combination were presented.

The association of cirrhosis of the liver and carcinoma of this organ is readily explained when we remember the presence in the liver of many structures epithelial in character. The association of sarcoma and cirrhosis of the liver is possibly rarer than the association of carcinoma and cirrhosis, and the presence of the former variety of tumor is more difficult to explain than the presence of the latter.

The following case, which occurred in Dr. Finley's wards in the Mortreal General Hospital, and which by his kind permission is here reported, represents a combination of an extreme grade of cirrhosis of the liver, with a large tumor mass in the right lobe, made up of sarcomatous tissues, and a number of secondary nodules scattered throughout the peritoneal cavity.

History. L. P., male, aged fifty-nine years, admitted February 15, 1900. When admitted the patient was incoherent, with a thick, halting speech, and quite unable to give any clear account of his illness. The meagre facts gained on careful questioning showed that he had used alcohol, in the form of gin and whiskey, to excess for a number of years, and had suffered from comparatively no illness of any duration up to his present attack. He stated that for three or four months he had a slight cough, with a little expectoration. He left work a month ago, because, he said, of cold sensations.

Three or four days before admission the patient's sister died, and he went on a long spree, lasting for forty-eight hours. The day before entrance into the hospital, while the patient was being shaved, he had an attack of cerebral paralysis, after which he was unable to raise his left arm or to move his left leg. He suffered from left-sided headache at the same time. A swelling of the abdomen, which the patient said began several days before the paralysis, increased with great rapidity subsequent to this seizure.

Condition on Admission. Patient is a man aged about sixty-five years, whose speech is so thick and indistinct as to render answers to questions almost unintelligible. He is extremely drowsy, the skin is muddy, and there are a few stellate veins about the nose, cheeks and forehead; subcutaneous fat moderate in extent, and muscles of fair size

2 FORD: SARCOMA AND CIRRHOSIS OF THE LIVER.

and firmness. The abdomen is greatly distended; the surface is covered with scratch marks, showing a slight dilatation of the superficial veins. There is dulness in both flanks, which changes to resonance with the shifting of the patient's body. The liver dulness extends from the fifth rib to the costal border, measuring three inches in nipple line; neither liver nor spleen is palpable.

The heart sounds are distant and feeble, apex impulse not palpable; pulse small and feeble, 120 to the minute. There is slight cyanosis of finger nails.

Complete left hemiplegia, the face being slightly drawn to the right side, the left labio-nasal fold shallower than the right. The left hand and arm and the left leg are quite powerless, the arm is held flexed across the chest; there is no rigidity of either extremity. The patellar reflexes are increased, the plantar present on the right side, absent on the left.

The day after admission the patient's condition became much worse. He developed great restlessness, and a dull, drowsy stupor; articulation was greatly impaired, and the pulse much diminished in strength and frequency; temperature between 97° and 98°. The patient died about midnight of the second day.

Diagnosis during Life. Cirrhosis of the liver and abdominal ascites, left-sided hemiplegia, and right-sided thrombosis of the cerebral vessels.

The autopsy was performed the day following the death of the patient.

Autopsy Notes. Body of a large, well-developed man of medium height; no jaundice; lips and mucous membranes pale; mouth and pharynx filled with clear watery fluid; marked lividity of dependent parts of the body, and complete rigor mortis in arms and legs; no petechia of skin; external genitalia normal.

Thorax: A few pleural adhesions at apex of right lung. Hypostatic congestion of both bases with slight acute inflammation of the walls of the larger bronchi. No areas of pneumonia or tuberculous consolidation. Pleural cavities free from fluid.

Larynx: Congested and slightly œdematous.

Thyroid : Normal.

Heart: Not enlarged; no pericardial adhesions; a thick layer of pericardial fat. Mitral valves thickened; aortic valves normal. Aorta not calcified. Heart muscle brownish.

Abdomen contains 4000 c.c., pale-yellow ascitic fluid, not bloodstained. Mesentery and omentum filled with small nodules the size of a pea, white or reddish; similar nodules scattered over peritoncal surface of abdominal muscles and of the diaphragm. The omentum was so filled with these nodules as to form a hard, stiff, ridge-like swelling, palpable just below the costal margin. Stomach and intestines normal; rectum normal.

Liver: The edge does not reach the costal margin. It is considerably shrunken in size, the surface hard, very rough, and granular. About the middle of the liver is a band of more nearly normal hepatic parenchyma which projects some distance from the otherwise hard and cirrhotic organ. On section the liver cuts with great difficulty, the fibrous tissue being greatly increased. The fibrosis is irregular in distribution, practically no normal hepatic tissue being left The cut surface is a pale gray in color. In the right lobe of the liver is a large tumor mass about 5x8 cm. in dimensions. About a soft, white friable centre is a dense, hard peripheral zone, grayish-white in color. Portal vein normal; no thrombosis.

Kidneys: Small, contracted, capsule strips off with great difficulty, leaving a slightly roughened, puckered surface. On section the fibrous tissue is much increased.

Pancreas: Normal; no hemorrhages.

Spleen: Not enlarged; capsule is soft, pale, and smooth. On section cortex and medulla are paler than normal.

Suprarenals: Normal.

Bladder: Contracted and muscle-wall thickened; mucous membrane normal.

Prostate: Enlarged and fibrous.

Brain: Meninges normal. The Sylvian artery on the left side just at its branching is occupied by a rather firm thrombus, whitish or grayish white in color, slightly adherent to the walls of the vessel. On section the brain is normal. No areas of softening to be made out in any portions.

Microscopical Examination of the Liver. Microscopical examination of various portions of the liver reveals almost pure fibrous tissue infiltrated with small round cells and small spindle cells, only a few liver cells being left intact. In some areas there is a well-marked fatty degeneration of the liver cells, with considerable injection of the capillaries where the liver lobules can can be made out; the cirrhosis is seen to be *interlobular* in character, while in much of the organ the lobules have been quite destroyed by the new tissue, thus representing a condition of *intralobular* cirrhosis as well.

Microscopical examination of the tumor in the right lobe of the liver shows the ceutral part to be composed of necrosed, broken down, sarcomatous bodies, and the periphery to consist of dense fibrous tissue infiltrated with small round and spindle cells. The central part stains badly, but shows chiefly sarcomatous cells—both spindle cells and round cells.

Nodules in the peritcheum are found to be composed of similar spindle cells, with many bloodvessels scattered through the matrix of fibrous tissue.

Anatomical Diagnosis. Hypostatic congestion of lungs; congestion of larynx and trachea; sclerosis of mitral valves; cirrhosis and sarcoma of liver, with secondary nodules in mesentery, omentum, and peritoneum; hypertrophy of prostate and of muscle wall of the bladder; thrombosis of Sylvian artery, left side.

The presence of cirrhosis of the liver in this case is explained by the intemperate habits of the patient, who had evidently been a chronic alcoholic. The liver corresponds in type to the ordinary *atrophic cirrhosis* of Lænnec or the alcoholic cirrhosis, and the clinical history of the patient and the development of ascites are both explained by the condition of this organ.

The presence of the huge mass of sarcomatous tissue in the right lobe of the liver is somewhat more difficult to explain. It is a definite sarcoma of a combination of round and spindle cells. Sarcoma of the liver occurs in two varieties, primary and secondary. The primary sarcomas are exceedingly rare, and it has often been doubted by pathologists whether they ever do occur. Genuine cases are recorded, however,

4 FORD: SARCOMA AND CIRRHOSIS OF THE LIVER.

by Horup, Lancereaux, Arnold, Windrath, Waring, von Kahlden and others. Such tumors are said to arise from the walls of the portal vein and from the smaller bloodvessels, and von Kahlden states that frequently older cirrhotic changes in the liver exist as well. While the presence of cirrhotic changes is admitted by Quincke and Hoppe-Seyler to be a possible factor in causing the development of *carcinoma* of the liver, they do not admit that a similar cirrhotic condition is capable of producing *sarcomatous* growths. Those writers who believe that cirrhosis may cause sarcoma, do not quote any cases in which such a definite combination has been seen.

Secondary sarcomas occur in the form of metastatic tumor nodules scattered through the substance of the liver, or in the form of a diffuse sarcomatous infiltration. The primary seat of such a tumor is usually the skin or the choriod coat of the eye. The most frequent variety of secondary sarcomas is the melanotic sarcoma, the metastases of which give the liver a dark-brown or black appearance on section. The present sarcoma was not melanotic, and the pigmented coat of the eye and of the skin may be eliminated as a primary seat for this growth.

Its presence as a large tumor nodule in one lobe of the liver, unassociated with any other nodules of this organ and unassociated with any tumor nodules in other parts of the body, except the small metastases in the peritoneum and omentum, point to its being possibly primary in the liver. This cannot be stated with positiveness, however, for it is impossible to eliminate as the primary cause of any tumor masses in the liver a tumor of some one of the other organs, or some variety of cutaneous tumor which might have been removed years prior to the autopsy. It is a common occurrence in large autopsy-rooms to find secondary tumor masses in the internal organs of the body which give comparatively few symptoms during life, and which are not necessarily the cause of death, the presence of which is explained only by the discovery that the patient had, possibly some years previous to his death, some tumor removed from the skin or subcutaneous tissues.

The pea-sized bodies in the omentum and in the peritoneum were evidently derived from the tumor of the liver, or possibly from that tumor, which might have been the primary seat of both. At any rate, the presence of the sarcomatous mass in the liver is not explained unless it be considered as a primary tumor, and its association with cirrhosis of this organ must be considered quite unique. The examination of the literature of cirrhosis of the liver, especially the standard textbooks and the various medical indices, fails to reveal any quotations of a similar combination of sarcoma and cirrhosis, although such cases have doubtless been already reported, possibly under different names, yet the combination represented by the present case is, as far as we know, the first case to be reported in this country.

