

IMAGE EVALUATION TEST TARGET (MT-3)

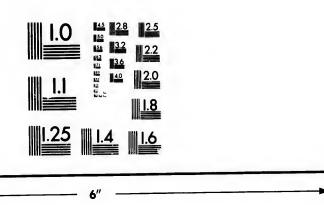

Photographic Sciences Corporation

23 WEST MAIN STREET WEBSTER, N.Y. 14580 (716) 872-4503

STATE OF THE STATE

128 123 1123

CIHM/ICMH Microfiche Series. CIHM/ICMH Collection de microfiches.



Canadian Institute for Historical Microreproductions / Institut canadian de microreproductions historiques



(C) 1985

Technical and Bibliographic Notes/Notes techniques et bibliographiques

	12X	16X		20X		24X		28X		32X	
	ocument est fi	at the reductio Imé au taux de 14X					26X		30X		
V	Additional cor Commentaires	mments:/ s supplémentai		on as tollow	rs : [79]-8	i p.					
	lors d'une res mais, lorsque pas été filmée	tauration appar cela était poss s.	raissent dans Jible, ces pag	le texte, jes n'ont	[70] 9	obtenir l	a meilleure			içon a	
	Blank leaves added during restoration may appear within the text. Whenever possible, these have been omitted from filming/					slips, tissues, etc., have been refilmed ensure the best possible imaga/ Les pages totalement ou partiellement obscurcies par un feuillet d'errata, une etc., ont été filmées à nouveau de faco					
	along interior Lare liure serr	may cause sha margin/ ée peut causer ong de la marg	de l'ombre d			Seule éc	tion availa lition dispo holly or pa	nible	oscured b	ov errata	
	Bound with other material/ Relié avec d'autres documents					Includes supplementary material/ Comprend du matériel supplémentaire					
	Coloured plates and/or illustrations/ Planches et/ou illustrations en couleur					Quality of print varies/ Qualité inégale de l'impression					
	Coloured ink (i.e. other than blue or black)/ Encre de couleur (i.e. autre que bleue ou noire)				V	Showthrough/ Transparence					
	Coloured maps/ Cartes géographiques en couleur					Pages détachées Pages détachées					
	Cover title mi Le titre de co	ssing/ uverture manq	ue		V		iscoloured, écolorées,				
	Covers restore Couverture re		Pages restored and/or laminated/ Pages restaurées et/ou pelliculées								
	Covers damag						amaged/ ndommage	ies			
7	Coloured cove						d pages/ e couleur				
origi copy which repre	nal copy avails which may be th may alter an oduction, or wi	ttempted to ob ble for filming bibliographica by of the image hich may signif if filming, are o	. Features of ally unique, as in the ficantly chan	this ge	qu'il de c poin une mod	lui a été et exemp t de vue image re lification	icrofilmé le possible d laire qui se bibliograph produite, o dans la mé ci-dessou	e se proc ont peut- nique, qu ou qui pe othode no	eurer. Les être uniq i peuven uvent exi	détails jues du t modifie iger une	

The copy filmed here has been reproduced thanks to the generosity of:

Medical Library McGill University Montreal

a

fier

ge

ta

ure.

The images appearing here are the best quality possible considering the condition and legibility of the original copy and in keeping with the filming contract specifications.

Original copies in printed paper covers are filmed beginning with the front cover and ending on the lest page with a printed or illustrated impression, or the back cover when appropriate. All other original copies are filmed beginning on the first page with a printed or illustrated impression, and ending on the last page with a printed or illustrated impression.

The last recorded frame on each microfiche shall contain the symbol → (meaning "CONTINUED"), or the symbol ▼ (meaning "END"), whichever applies.

Maps, plates, charts, etc., may be filmed at different reduction ratios. Those too large to be entirely included in one exposure are filmed beginning in the upps. left hand corner, left to right and top to bottom, as many frames as required. The following diagrams illustrate the method:

L'exemplaire filmé fut reproduit grâce à la générosité de:

Medical Library McGill University Montreal

Les images suivantes ont été reproduites avec le plus grand soin, compte tene de la condition et de la netteté de l'exempleire filmé, et en conformité avec les coeffitions du contrat de filmage.

Les exemplaires originaux dont la couverture en papier est imprimée sont filmés en commançant par le premier plat et en terminant soit par la dernière page qui comporte une empreinte d'impression ou d'illustration, soit par le second plat, selon le cas. Tous les autres exemplaires originaux sont filmés en commençant par la première page qui comporte une empreinte d'impression ou d'illustration et en terminant par la dernière page qui comporte une telle empreinte.

Un des symboles suivants apparaîtra sur la dernière image de chaque microfiche, selon le cas: le symbole → signifie "A SUIVRE", le symbole ▼ signifie "FIN".

Les cartes, planches, tableaux, etc., peuvent être filmés à des taux de réduction différents. Lorsque le document est trop grand pour être reproduit en un seul cliché, il est filmé à partir de l'angle supérieur gauche, de gauche à droite, et de haut en bas, en prenant le nombre d'images nécessaire. Les diagrammes suivants illustrent la méthode.

1	2	3		1
				2
				3
	4	_	2	
	1	2	3	

A HITHERTO UNDESCRIBED FRACTURE OF THE ASTRAGALUS. By Francis J. Shepherd, M.D., C.M., M.R.C.S. Eng., Demonstrator of Anatomy, M'Gill University, Montreal; Surgeon to the Out-Patient Department of the Montreal General Hospital, &c.

Last year I exhibited to this Society 1 a specimen of fracture of the astragalus found in a subject in the dissecting-room, Since then I have examined the condition of the astragalus in every subject dissected, and have been fortunate enough to obtain two more examples of the same fracture. From this I infer that it is by no means uncommon. The fact that this fracture is not mentioned in any of the text-books on surgery or special treatises on fractures would easily be accounted for by its only being discovered by dissection; it causes no deformity, and the symptoms it would give rise to during life would probably be In all three examples the fractured portion is the same, viz., the little process of bone external to the groove for the tendon of the flexor longus hallucis muscle. This process is on the posterior border of the astragalus, and overhangs the os To it is attached the posterior fasciculus of the external lateral ligament of the ankle-joint, called sometimes the posterior peroneo-tarsal ligament. Judging from the appearance of the fracture, it would seem that the process of bone is torn off by the ligament being put on the stretch in some twist of the foot.

In the first case the fractured portion of the astragalus is somewhat larger than in the other two, and is united to the main portion of bone by fibrous tissue and periosteum. It occurred in the right astragalus of a young man, aged about twenty-five years:

The second example of this fracture also occurred in a young man, and in the right astragalus; but in this there is no fibrous or other union, and the broken process is attached to the posterior peroneo-tarsal ligament. It is displaced slightly outwards, and some strands of periosteum pass between its upper surface and the main bone. The broken fragment is quite movable.

¹ A paper read before the Medico-Chirurgical Society, Montreal, April 14, 1882.

WE

of

it

tiı

fif

fa

in

at

po

in

in

m

le

C

f

p

n

In the third case the whole process is not broken off, but only a part of it. As in the first case, the fragment is united with the main bone by fibrous tissue. This specimen was found in the left astragalus of a woman, aged about sixty, whose bones had undergone fatty degeneration.

In all three cases there was no history, and no deformity was made out before dissection. The joints were perfectly healthy looking.

Supposing that this fracture was produced by some twist of the foot, I performed a number of experiments on the cadaver to endeavour to find out the cause. By flexing the foot, the posterior fasciculus of the external lateral ligament is put on the stretch; the tension is still greater when the foot is flexed and twisted out. In every case where this manœuvre was performed I failed, even when the greatest force was used, to break off the little process of bone mentioned above. If the subject was old, and the bones porous, the tip of the internal malleolus was torn off, and if the action was continued, the fibular attachment of the external lateral ligament. If the subject was a young adult, the tip of the internal malleolus was not broken, but the internal lateral ligament was torn away from it; and if the action was continued, the external lateral ligament was torn away from either its fibular or astragaloid attachment. The process of bone external to the groove for the flexor longus hallucis was never broken off, but always remained intact. Thinking that perhaps the fracture might be caused by jumping from a height, and landing on the heels with the foot flexed, and perhaps twisted out, I, in order to simulate this (imperfectly, I must admit), sawed several limbs across below the knee, and, flexing the foot applied force from above by means of a large mallet. Out of five trials I did not succeed once in fracturing the process to which the posterior peroneo-tarsal ligament is attached, but once fractured the sustentaculum tali of the os calcis. I was unable to produce this fracture does not disprove that it might be caused by a twist of the foot in jumping or otherwise, as I could but very imperfectly imitate the accident as it would occur during life. The sudden twist of the foot, and the force of the weight of the body, with its great leverage, would be difficult to imitate.

Whilst pursuing my investigations in regard to this subject, I

was struck by the fact that the process on the posterior border of the astragalus varies very much in different bones. In some it is almost absent, whilst in others it is very well marked, sometimes overhanging the os calcis considerably, and measuring three-fifths to half an inch in length. The attachment of the posterior fasciculus of the external lateral ligament also varies in extent; in some cases the whole ligament, or one strong strand of it, is attached to this process; in others it is attached to quite a large portion of the posterior and external border as well. This variety in the process and attachment of the ligament would, of course, influence greatly the production of the fracture. I also noticed, that when the groove for the tendon of the flexor longus hallucis muscle was deep the process was prominent, and vice versa.

May not this fracture account for some cases of sprained ankles which are so slow to recover, and which occasionally leave permanent lameness, or at any rate weakness? In such cases as I have described, it is probable that any motion of the foot (as flexion and twisting out) which puts the posterior peroneo-tarsal ligament on the stretch would be painful. Some may say that this is not a fracture at all, but merely an example of an ununited epiphysis, as is seen occasionally in the acromion process of the scapula. I have thought of this, and discarded the theory for the simple reason that in the astragalus there is only one ossific centre, viz., in the body of the bone. I have never yet seen, in the numerous examinations I have made of the astragalus in new-born children, a special centre for this Again, if it were an epiphysis, there would of necessity be a layer of cartilage between this process and the main bone. Dr. Ino Neill, in the American Journal of Medical Science of 1849, describes a fracture of the posterior extremity of the astragalus found in a dissecting-room subject. In this case, however, there was great deformity, with dislocation of the anterior portion forwards; the tibia was forced down between the fragments, and greatly separated them. The fractured portion consisted of the whole posterior border, and included the groove for the flexor longus hallucis.

Note.—Since writing the above, an astragalus (right) has come into my possession, in which the process on the posterior border has been broken off, and bony union has taken place.

VOL. XVII.

s

S

е

r

d

d,

d

ff,

le

al

ıs

m

le

er

)S d

d

t

f

O

ıt

ıt

€,

d

f

Ι

