

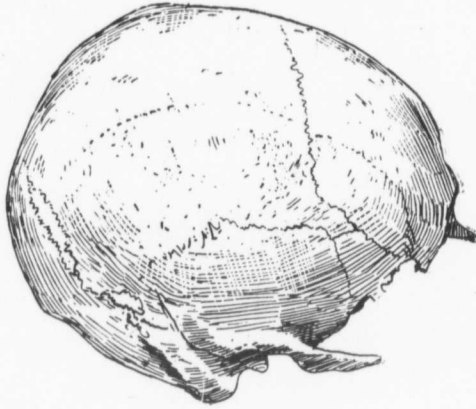


Fig. 100. No. 19.

*Cranioscopy.**Craniometry.*

		Millimetres.
Face gone.	1	200
Age, 70	2	141
Sex, male	3	141
Sutures, serrations fine but not deep	4	101
Pterion, H	5	105.5
Inion, 3	6	116
Lateral parietes, moderately full	7	11
Glabella, small	8	115
Superciliary ridges, medium	9	137
Forehead, retreating	10	77
Frontal eminences, indistinct	11	45
Vault, keel-shaped	12	300
Median line, vertex $4\frac{1}{2}$ centimetres behind bregma	13	235
Probola, globular, prominent	14	298
Sub-iniac curve, extends below condyles	15	533
Mastoid processes, short, wide	16	
Wormian bone, one in temporo-occipital suture.	17	
	18	
	19	
	20	70.5
	21	71.6
	22	95.7
	23	70.5

See page 60 for Key to Measurements.