

PLATE I.



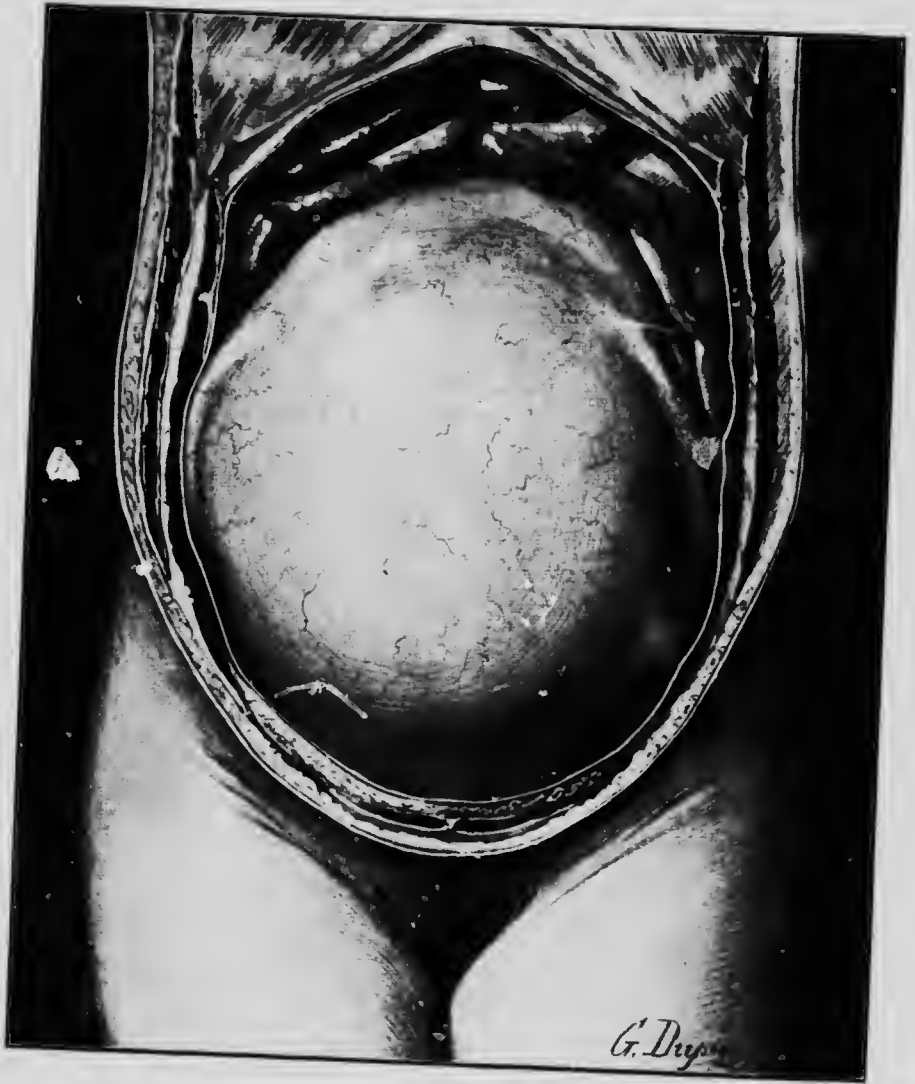

The uterus at full term, seen from in front.
(From the Author's 'Manual of Midwifery.'