

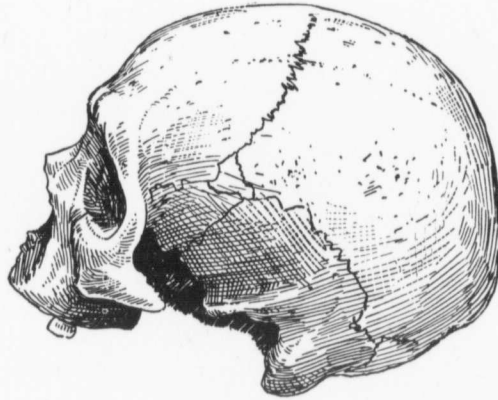


Fig. 85. No. 4

*Cranioscopy.**Craniometry.*

|                                                 |    | Millimetres. |
|-------------------------------------------------|----|--------------|
| Age, 40 .....                                   | 1  | 202          |
| Sex, male .....                                 | 2  | 146          |
| Sutures, serrations simple, intermaxillary      | 3  | 136          |
| slightly marked .....                           | 4  | 97           |
| Wormian bones, two present, in lambdoid and     | 5  | 110          |
| masto-occipital sutures .....                   | 6  | 110          |
| Inion, O .....                                  | 7  | 20           |
| Pterion, H .....                                | 8  | 110          |
| Artificially lengthened occipital foramen comes | 9  | 122          |
| to E. ....                                      | 10 | 48           |
| Lateral parietes, bulging .....                 | 11 | 70           |
| Glabella, prominent.....                        | 12 | 289          |
| Superciliary arches, prominent .....            | 13 | 235          |
| Frontal eminences, absent .....                 | 14 | 280          |
| Forehead, receding .....                        | 15 | 515          |
| Vault culminates at bregma .....                | 16 | 90           |
| Conformation of vault, roof-shaped .....        | 17 | 132          |
| Probola, projecting and rounded .....           | 18 | 53           |
| Sub-iniac curve, flattened .....                | 19 | 30           |
| Mastoid process, large, tubercular .....        | 20 | 72.2         |
| Hollow at root of nose, shallow .....           | 21 | 66.4         |
| Inferior border of nares, shallow curves.....   | 22 | 88.1         |
| Muscular attachments all well marked.....       | 23 | 67.3         |

See page 60 for Key to Measurements.