

consequently regarding their prevention and treatment and our social obligations.

These cases are comparatively simple, for we meet in them a chain of well connected symptoms



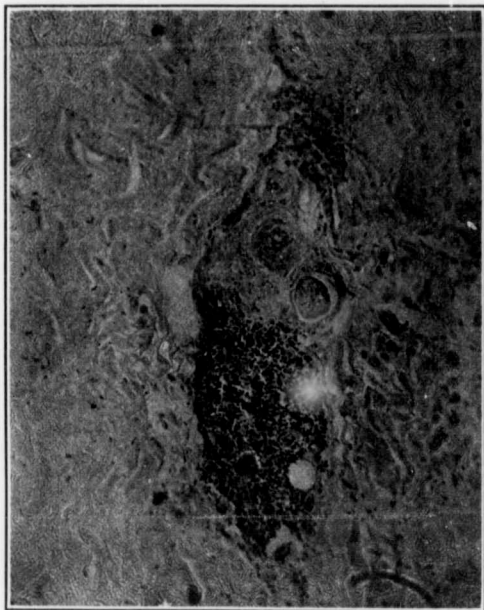

FIG. 3.—Inflammatory granulomatous infiltration around the vasa vasorum of the adventitia with endarterial obliteration and thickening; magnified 75 times.

and circumstances. Frequently, however, conditions are more complicated and not so definitely connected. This, for instance, is the case in causes which enter into the production of the much talked