



Fig 130. D. (Mound, Arkansas.)



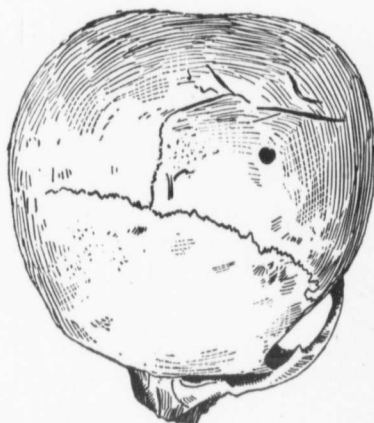

Fig. 131. D. (Mound, Arkansas.)

Cranioscopy.

Lower part of occiput broken.	1
Age, 40.....	2
Sex, female.....	3
Sutures, simple, sagittal depressed posteriorly	4
Pterion, H.....	5
Artificially lengthened occipital foramen posterior border of foramen broken.....	6
Lateral parietes, moderately prominent.....	7
Glabella, small.....	8
Superciliary ridges, small.....	9
Forehead, receding.....	10
Frontal eminences, very small.....	11
Inion, 0.....	12
Probola, flat.....	13
Sub-iniac curve, flat.....	14
Mastoid process, small.....	15
Hollow at root of nose, shallow.....	16
Inferior border nares, curves wide and shallow	17
	18
	19
	20
	21
	22
	23

Craniometry.

Millimetre.

1	150
2	144
3	143
4	92
5	123
6	109.5
7	13
8	94
9	120
10	62
11	
12	322
13	220
14	250
15	470
16	96 (app.)
17	133
18	55
19	27
20	96.
21	63.8
22	74.7
23	95.3

See page 60 for Key to Measurements.