

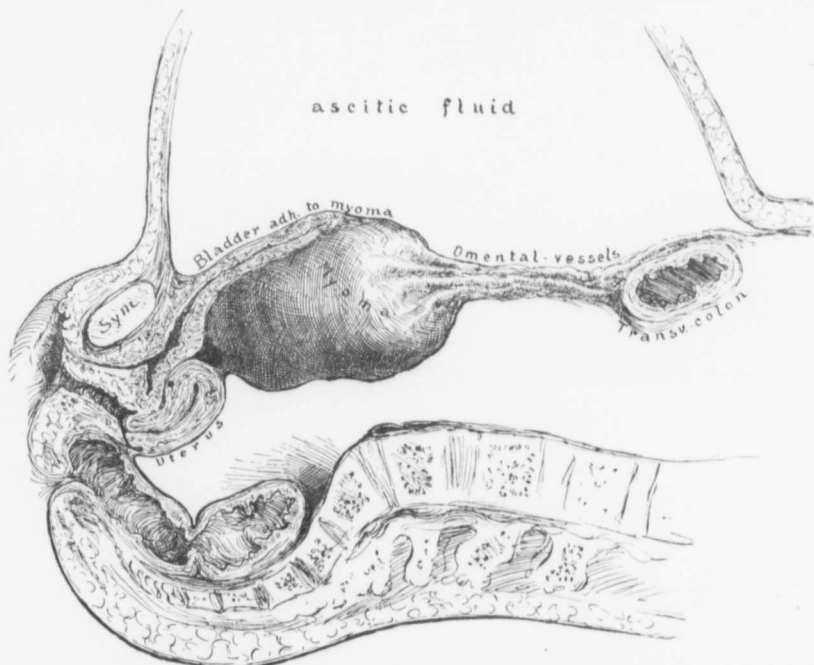


FIG. 1.—A PARTIALLY PARASITIC UTERINE MYOMA ASSOCIATED WITH 51 LITERS OF ASCITIC FLUID.

Attached to the fundus by a narrow pedicle is a subperitoneal myoma. Plunging into the top of the myoma are the omental vessels. The omental fat has almost entirely disappeared. The myoma is intimately blended with the posterior surface of the bladder. The abdomen is markedly distended with ascitic fluid. The small intestines were effectually held back by the tumor and omental vessels.