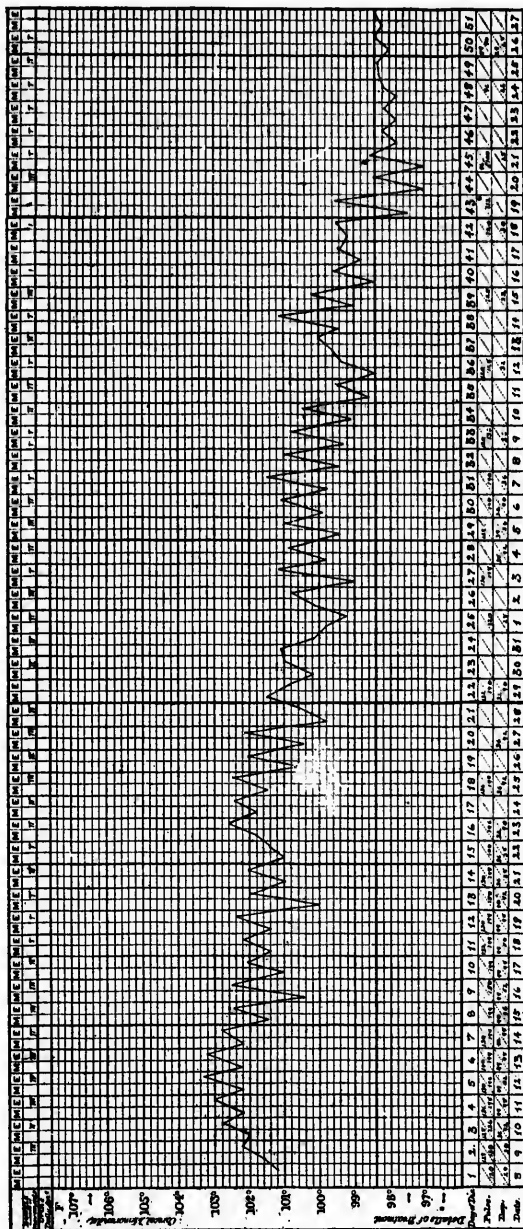




TEMPERATURE RANGE IN A CASE IN WHICH MARKED ENLARGEMENT OF THE LIVER WAS ASSOCIATED WITH SYMPTOMS RESEMBLING THOSE OF TYPHOID FEVER, IN A YOUNG CHILD.