

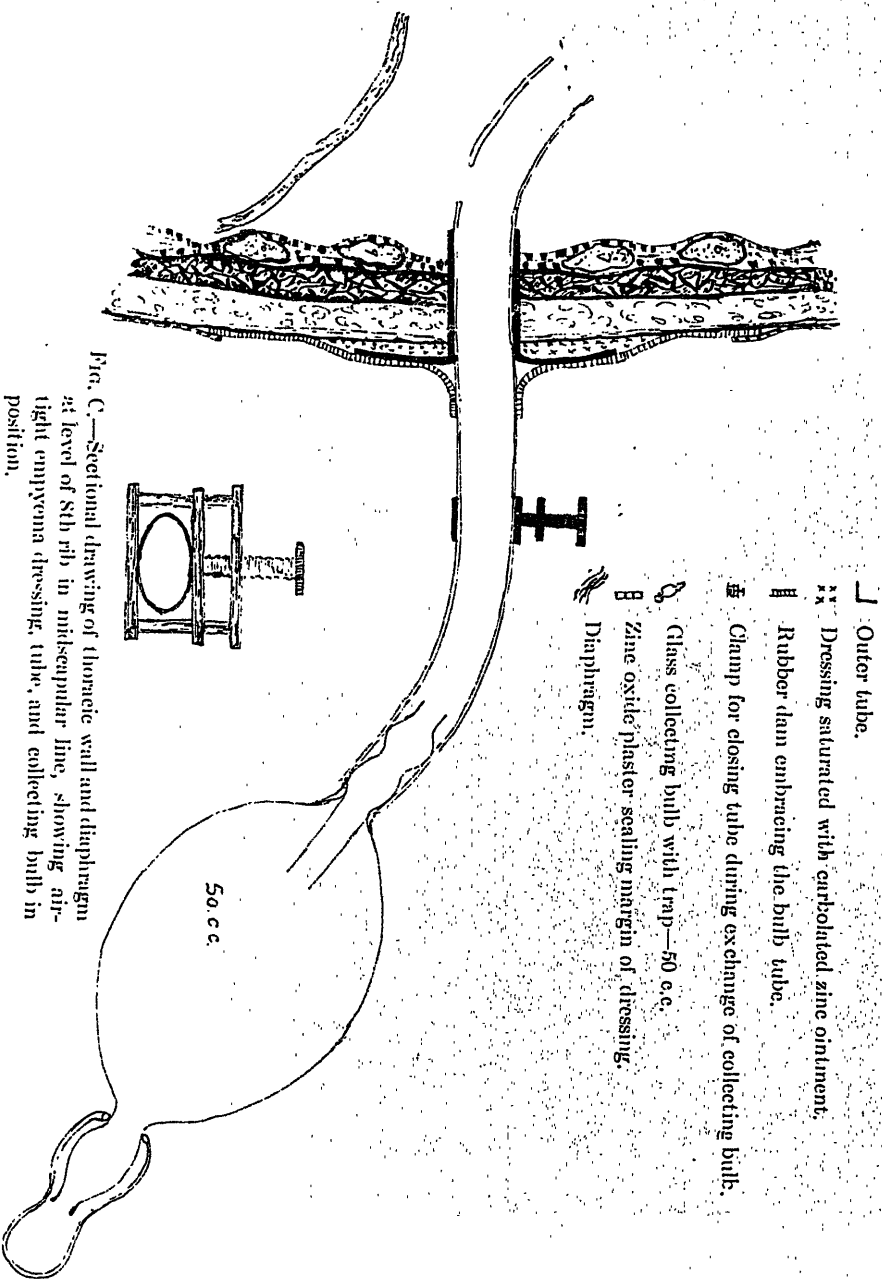


Fig. C.—Sectional drawing of thoracic wall and diaphragm at level of 8th rib in midscapular line, showing air-tight empyema dressing, tube, and collecting bulb in position.