PLATE I



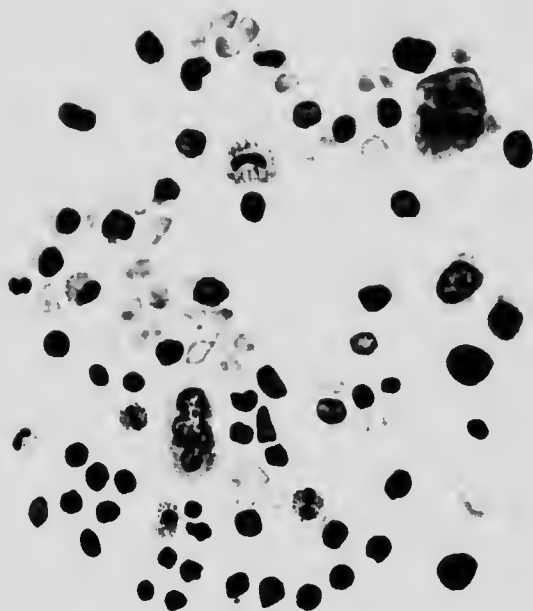

II. BONE MARROW OF AN INFANT FROM TRANSVERSE
SECTION OF NORMAL FEMUR

Hem. & Eryth. — Zeiss micro. 6

Presented by Dr. Gruner