

in the hands, not in one more than another, and sometimes these occurred in her feet as well.

Twenty-two months ago, when ill with pneumonia, she had some pain down the inside of the right arm, but this passed away on convalescence. Sixteen months ago, when the second to last child was born



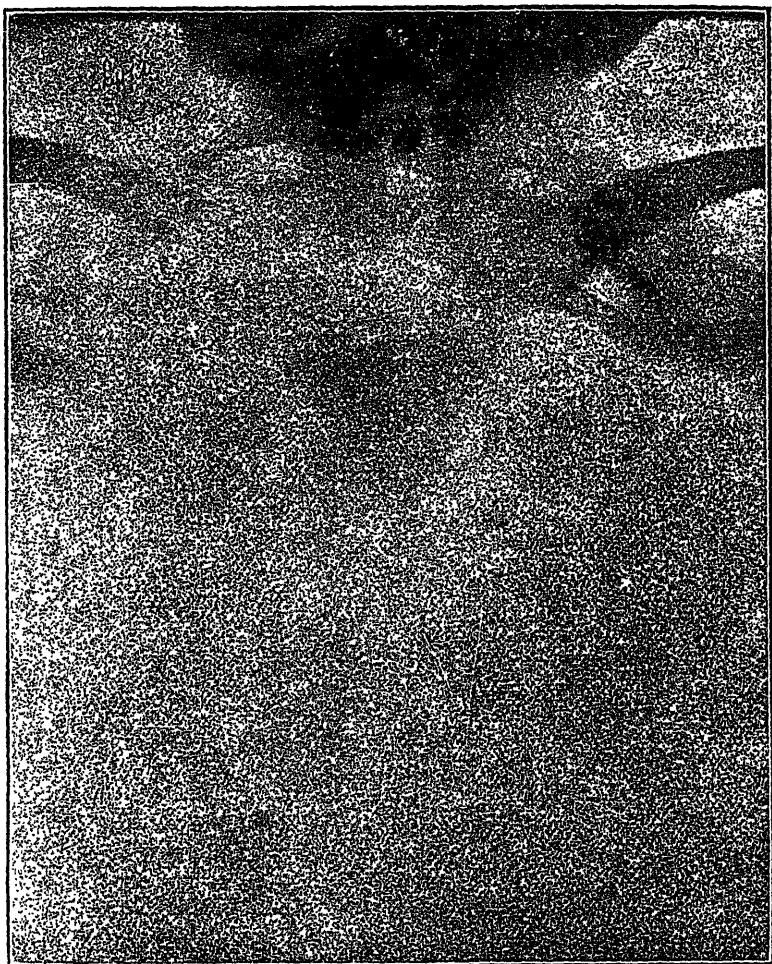

she again complained of pain and numbness in the right hand and forearm. She describes these pains as like toothache radiating down the inside of the forearm from the elbow, affecting all the fingers. She found that this was relieved by elevating the arm above the head. The numbness was in the same region on the inside of the forearm. The cramps became more frequent and more severe, affecting the fingers