

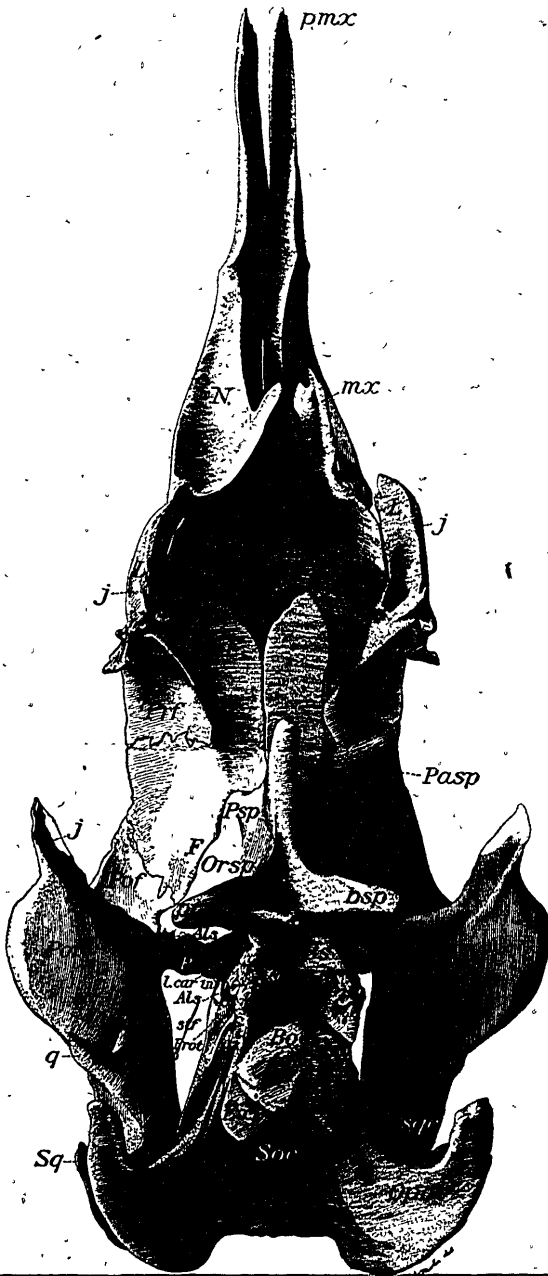


Figure 5. Cranium of *Edmontosaurus*, Cat. No. 2289; $\frac{1}{3}$ natural size; inferior aspect. *Als*, alisphenoid; *Bs*, basisphenoid; *Boc*, basi-occipital; *bsp*, process of basisphenoid; *Ezo*, exoccipital; *F*, frontal; *j*, surface for jugal; *L*, lachrymal; *l. car. in.*, lower entrance of internal carotid artery; *mx*, surface for maxillary; *N*, nasal; *occ*, occipital condyle; *Opot*, opisthotic (paroccipital process); *Orsp*, orbitosphenoid; *P*, parietal; *Pasp*, parasphenoid; *pmx*, surface for upper limb of premaxillary; *Pof*, postfrontal; *Prf*, prefrontal; *Prol*, prootic; *Psp*, presphenoid; *pt*, surface for pterygoid; *q*, surface for quadrate; *Sq*, squamosal; *sqc*, squamosal cotylus; *Soc*, supra-occipital; *stf*, supra-temporal fenestra.