

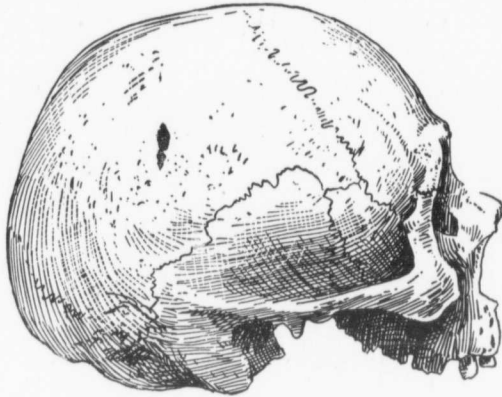


Fig. 103. No. 21.

*Cranioscopy.**Craniometry.*

		Millimetres.
Age, 66-70	1	192.5
Sex, male	2	141
Sutures, almost obliterated, excepting the lamb- doid	3	140
.....	4	97
Pterion, H	5	107
Inion, 2	6	111
Artificially lengthened occipital foramen, I.	7	13
Lateral parietes, vertical, flattened	8	111
Glabella, small.	9	130
Superciliary ridges, medium	10	74
Frontal eminences, indistinct.	11	51
Forehead, straight	12	304
Median line, elevated at sagittal suture	13	230
Probola, prominent	14	302
Sub-iniac curve, on level with condyles	15	532
Hollow at root of nose, medium	16	84
Inferior border of nares, the sides asymmetrical	17	137
owing to marked deviation of septum nasi	18	60
to the left.	19	27.5
.....	20	73.2
.....	21	68.7
.....	22	90.6
.....	23	72.7

See page 60 for Key to Measurements