

PLEURO-PNEUMONIA CONTAGIOSA.



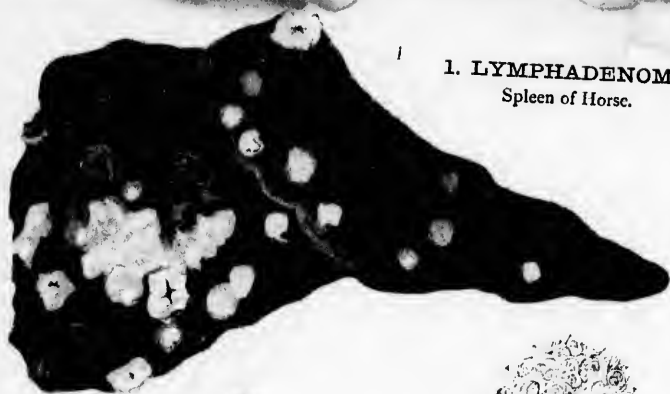

1. LYMPHADENOMA.
Spleen of Horse.



2. LYMPHADENOMA.
Microscopic view $\times 300$.



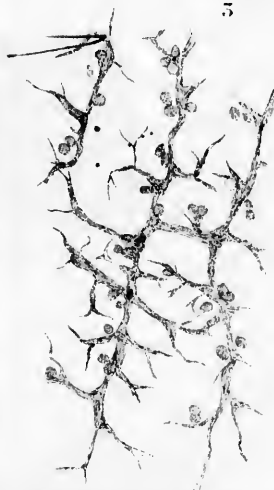

3. LYMPHADENOMA, showing Fibres.
Some of the Cells pencilled out. $\times 300$.