diseases of childhood, whooping-cough, measles, chicken-pox. Family history negative. Three years ago this patient had an ischio-rectal abscess, which was then opened, but left a fistula which still discharge. He has had two small abscesses in the same region since, which broke of themselves. This patient had a pretty profuse hæmorrhage about fifteen months since, which kept him in bed for about three weeks. He was gradually allowed to work, and evidently did not always feel able for his task, for he consulted a physician in his own country (Ireland) in March, and this physician advised that he should come to Canada



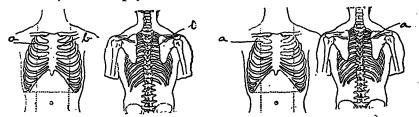

Case III. Fig. 4.—a. Fibroid condition; b., disseminated condition. Left figures, April 27th, 1904. Right figures, July 11th, 1904.

10	rte		25	26	27	28	19	30	/	2	3	4	خ	6	2	8.	9	10	11.	12	13	14	15
300	th	<b>~</b> /			1:	2	3	4	5	6	7.	8	9	10	//:	12	13	14	15	16	17	18	19
		·		le'			•		••	1/1:	į٠	1,,	;:	<u>.</u> :	; 1	::::: ::::::::::::::::::::::::::::::::	٠:,	<u>'</u>		11			
	/02						202	īl	15.	5	c	ser	um	ien	30	: 1	noi	uls	tion	e	Su	ly 20	2
17	101			1	٠٠,	711	٠., ١	11:1	1.	<u>;</u> ;.;	•:	.;;		:::		=		•					
1	1000		7	17	17	Ι.Λ			: .		14		ic.	:	÷.								
	000	Ŀ	/	V	V	$\bigvee$		<u> 11 :</u>	-	ijΖ.							ľ	K			$\frac{2}{3}$		
	020	à		-			V	-		., .		1.				8	,		$\bigvee$		,		
	7	1			CC	. 3	-	11		00	.0	ับ	:	•			6.9	ça		-		CC	i.
	76	3			ها	. <u>G</u>	;,1	1	: 1	9	,0	0	:1:	: ::	:::.		6	٠		::	::	9	6
Pu	lse	Ť		98/	94/102		94/100	:::	90/	117	111	84/90	11	::	::	=:	80/	11.	٠.,	1 i	90/		90
R.	ø		24/1		-12-				23/26	.,.		1	٠,	- :			20/22					٠	20/20
7	itur,	,	沙	孙	弘	3	31 <sub>10</sub>	35	洂	307	377	31	37	307	310	314	37/1	猫		37	37	3#	37
:							11.5			lli:			; ; ;				,	,	,,	:::	. fr	7.	<u> </u>

## CASE III. CHART 4.

in order to regain his health. The condition shown on his chart shows well the extent of the old fibrous lesion and also the more recent infiltration of a disseminated nature; but in addition to beginning infiltration left that the effects of  $_{
m in}$ the At the present time he still has a few bacilli are also shown. in his expectoration, which, by the way, as will be noted, has diminished from one ounce to about half a dram in the twenty-four hours, while the