

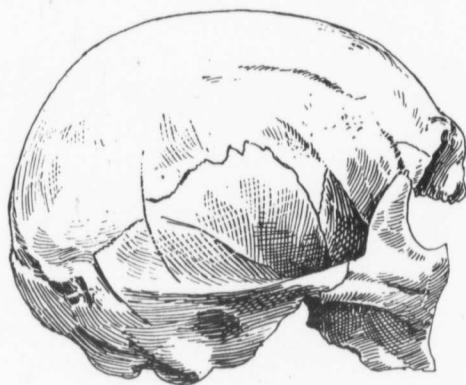


Fig. 95. No. 14.

*Cranioscopy.**Craniometry.*

		Millimetres.
Almost all face gone.	1	193
Age, 60	2	144
Sex, male	3	134
Sutures, sagittal and coronal almost obliterated.	4	94
Pterion, H	5	105
Inion, 4	6	105
Artificially lengthened occipital foramen comes to E	7	15
	8	115
Lateral parietes, bulging	9	120
Glabella, prominent	10	69
Superciliary ridges, very pronounced	11	50
Frontal eminences, absent	12	295
Forehead, receding	13	245
Probola, bulging	14	275
Sub-iniac curve, extends below condyles	15	510
Mastoid process, short, thick, rough	16	
Malar bones, thick, wide, projecting	17	
Wormian bones one in lambdoid suture, close to lambda	18	
	19	
	20	74.6
	21	65.2
	22	89.5
	23	69.4

See page 60 for Key to Measurements.