

b. Defect in
antricular
septum.

h. Inferior vena
cava.

d. Muscular ridge
Eustachian valve
and Annulus
ovalis absent.

e. Dilated coronary
sinus.

f. Sinus of right
ventricle.

Fig. 1.



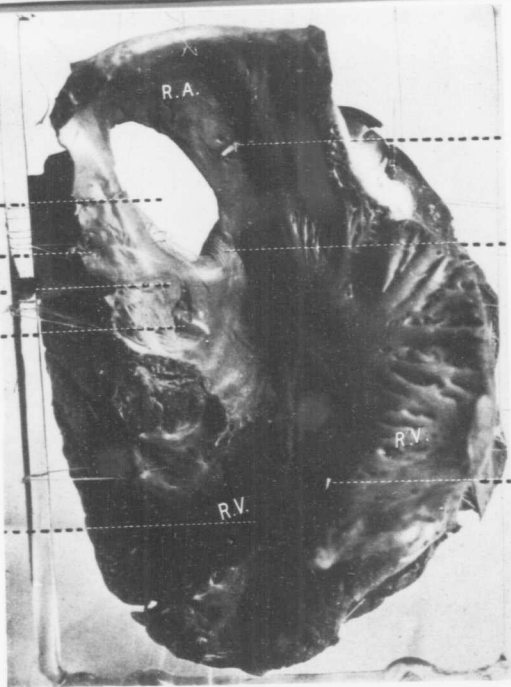

g. Superior vena
cava.

c. Interauricular
septum.

i. Passagetto
corus.