

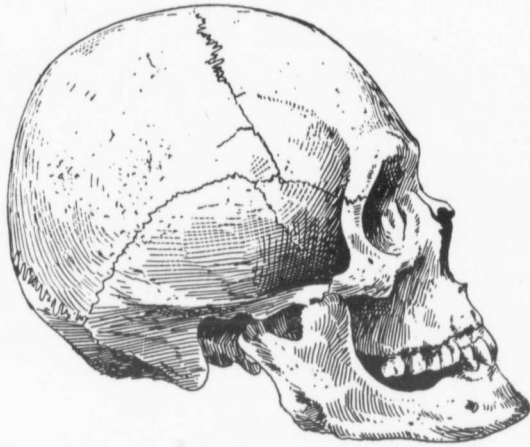


Fig. 104. No. 22.

*Cranioscopy.**Craniometry.*

		Millimetres.
One side of skull gone.	1	
Age, 30.....	2	
Sex, female	3	135
Sutures, serrations deep and intricate.....	4	99
Pterion, H	5	106
Artificially lengthened occipital foramen, I.....	6	
Lateral parietes, protuberant.....	7	13
Glabella, small.....	8	110
Superciliary ridges, small	9	112
Frontal eminences, absent.....	10	
Forehead, straight	11	
Mastoid processes, small.....	12	290 (app.)
Hollow at root of nose, medium	13	
Inferior border of nares, heart-shaped.....	14	
	15	
	16	82
	17	124
	18	51
	19	27
	20	
	21	
	22	93.4
	23	

See page 60 for Key to Measurements.