

BRONCHO-PNEUMONIA, or so-called American Contagious
Pleuro-Pneumonia.

MA.



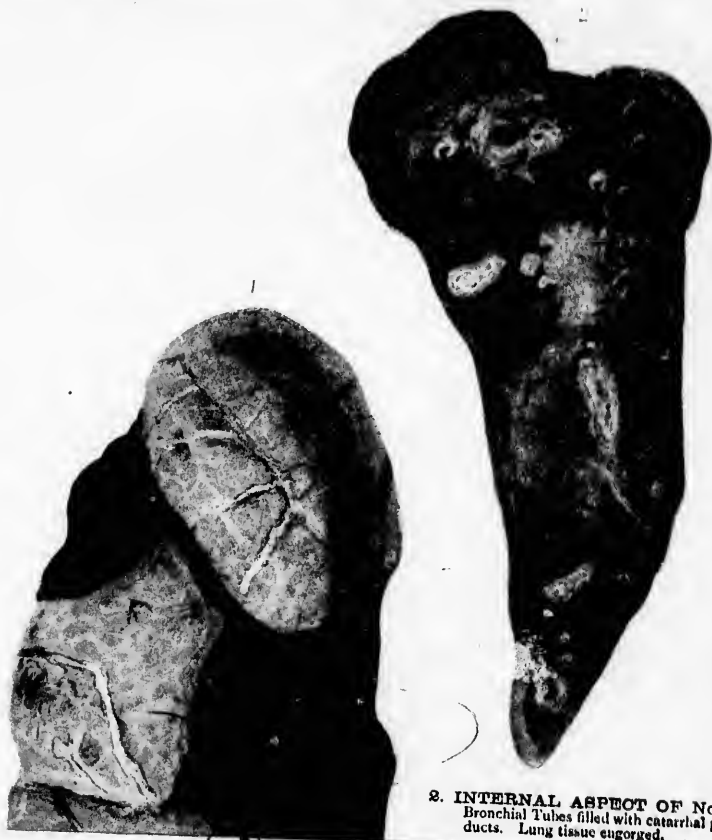

2. INTERNAL ASPECT OF No 1.
Bronchial Tubes filled with catarrhal pro-
ducts. Lung tissue engorged.

Fibres,
no.