

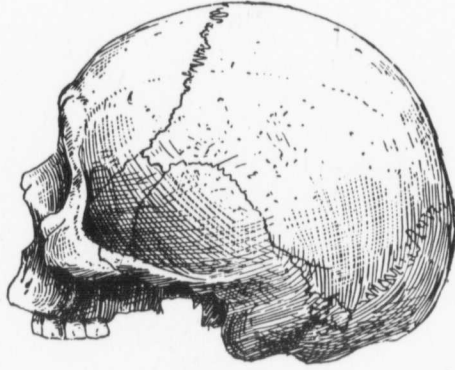


Fig. 88. No. 7.

*Cranioscopy.**Craniometry.*

		Millimetres.
Age, 45.....	1	186
Sex, male.....	2	143
Sutures, simple, sagittal depressed between	3	134
parietal eminences and lambda. Depression	4	97
in left lambdoid suture.....	5	110
Wormian bones, small one in masto-occipital	6	110
suture.....	7	19
Inion, 2.....	8	103
Pterion, H.....	9	115
Artificially lengthened occipital foramen comes	10	83
to I.....	11	29
Lateral parietes, markedly bulging.....	12	297
Glabella, medium.....	13	232
Superciliary ridges, medium.....	14	267
Frontal eminences, rudimentary.....	15	499
Forehead, receding.....	16	91
Vault culminates at bregma.....	17	140
Probola, small, smoothly rounded.....	18	47
Sub-iniac curve, extends below condyles.....	19	27
Mastoid process, small, rough.....	20	76.8
Hollow at root of nose, shallow.....	21	67.8
Inferior border of nares, heart-shaped.....	22	88.1
	23	72.0

See page 60 for Key to Measurements.