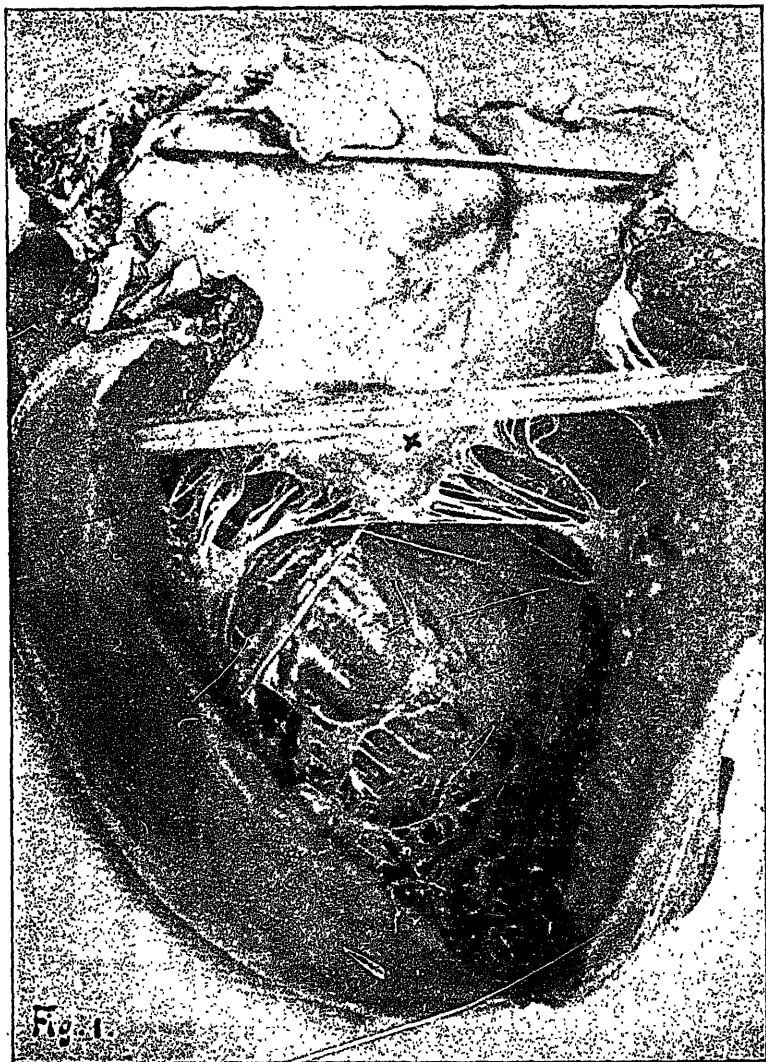




View of Left Ventricle and Mitral Valve, with (x) point of attachment
[*aberrant chordae tendineae*].