

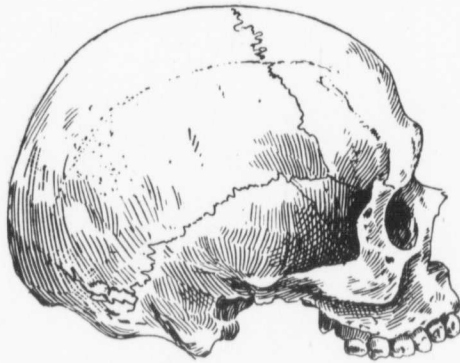


Fig. 113. No. 45.

*Cranioscopy.**Craniometry.*

		Millimetres.
Left zygoma gone.	1	185
Age, 25.....	2	127.5
Sex, female	3	135
Sutures, serrations simple	4	93
Pterion, H	5	104.5
Inion, O	6	106
Artificially lengthened occipital foramen, A ..	7	10
Lateral parietes, flat	8	109
Glabella, small.....	9	118
Superciliary ridges, prominent	10	Imperfect.
Frontal eminences, small, united	11	Imperfect.
Forehead, straight	12	285
Probola, medium.....	13	227
Sub-iniac curve, broken.....	14	275
Mastoid process, short, thick.....	15	502
Vault, beautifully curved	16	76 (app.)
	17	128 (app.)
	18	48
	19	28.5
	20	68.9
	21	72.9
	22	88.0
	23	72.9

See page 60 for Key to Measurements.