

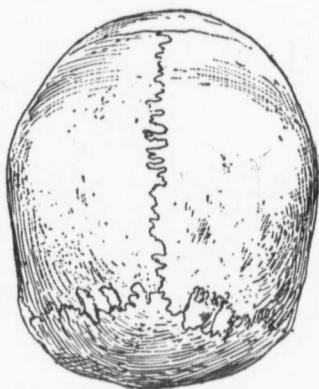


Fig. 125. No. 80.

*Cranioscopy.**Craniometry.*

		Millimetres.
One half (lateral) of face gone.	1	182
Age, 25	2	134
Sex, female	3	135
Sutures, extremely simple	4	93
Pterion, H.	5	108
Inion, 3	6	105
Artificially lengthened occipital foramen E.	7	11
Lateral parietes, slightly curved and protuberant	8	112
	9	126
Glabella, small	10	67
Superciliary ridges, small	11	39
Frontal eminences, well-marked	12	290
Forehead, straight	13	232
Probola, globular	14	270
Sub-iniac curve, extends below condyles	15	502
Mastoid process, small, slender	16	
Hollow at root of nose, absent	17	
Wormian bones, four present, in lambdoid suture, two to left and two to right of lambda. The two to the right are large and united by a suture, those to left are smaller and separate from one another	18	
	19	
	20	73.
	21	69.4
	22	86.1
	23	74.1

See page 60 for Key to Measurements.