



FIG 1. Shows loss of power in the face and upper extremities ; the feet are held in normal position, showing that the muscles of the legs have not lost their tone. Atrophy of the deltoid is well shown ; also some of the face.



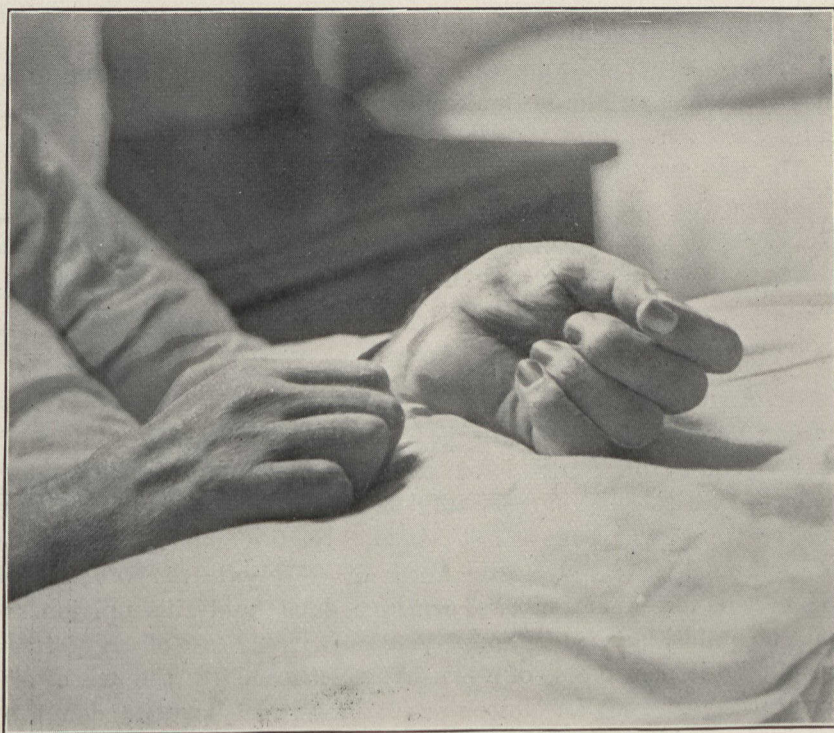

FIG. 2. Showing atrophy of the thenar and interosseous muscles ; also the ape—or claw-hand.