

bourhood of and behind the orbits the cranium has been also crushed downward and fractured and many of the bone fragments lost. The anterior half of the skull is better preserved, more particularly on the

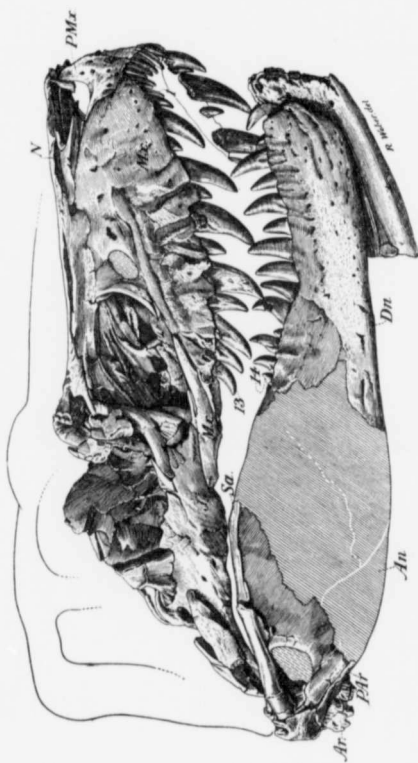

Figure 8. Skull of the type of *Gorgosaurus libratus*; right lateral aspect. Cat. No. 2120. $\frac{1}{4}$ natural size. An, angular; Ar, articular; Dn, dentary; J, jugal; Mx, maxilla; N, nasal; PAr, prearticular; PMx, premaxilla; Sa, surangular; 1 and 13, first and thirteenth maxillary teeth; 14, fourteenth mandibular tooth.

right side where the outer surface of the maxilla, premaxilla, and dentary are seen to advantage. The anterior end of the nasal bones and the left premaxilla are in equally good condition. All the teeth of the right maxilla, of both premaxillae and of the right dentary as well as the more anterior ones of the left maxilla and dentary are in place, and in each