

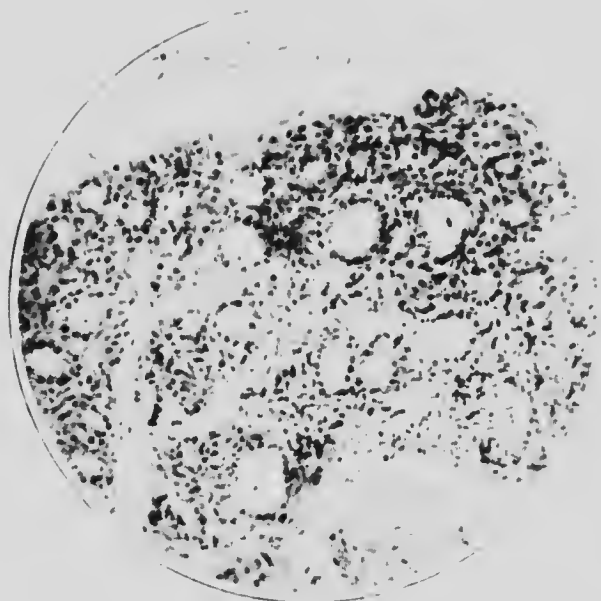


Fig. 2. Section of normal adult thyroid gland; magnified 1,000 diameters.

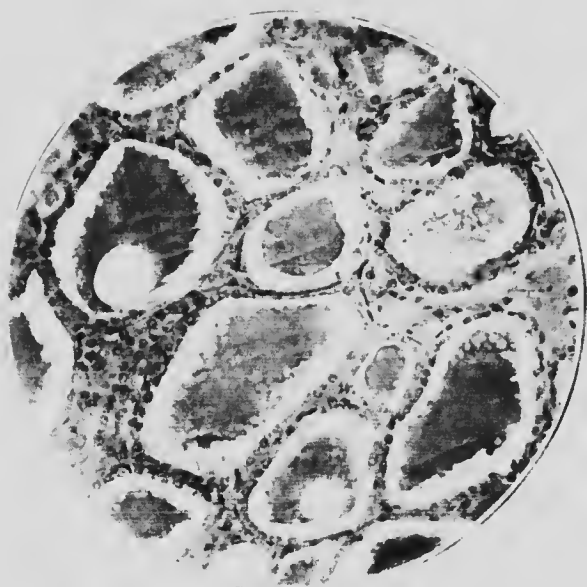

Fig. 3. Section of normal adult thyroid gland, showing follicles filled with colloid; magnified 1,000 diameters.