The X-Ray Applied to Medical Science

LET THE HOSPITAL TUG AT THE
PURSE STRINGS OF YOUR KINDNESS
EVEN AS THE NEEDS OF LITTLE
CHILDREN TUG AT THE HEART
STRINGS OF THE HOSPITAL'S MERCY.

FOREIGN BODIES LOCATED AND REMOVED



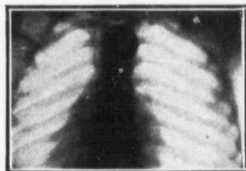

A Cent in Gullet.



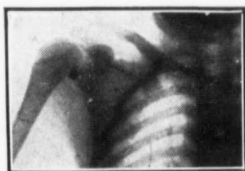

Rifle Bullet in Shoulder.



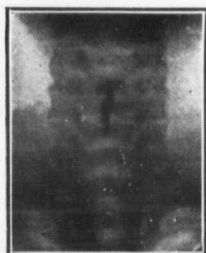

A Collar Stud in Neck.



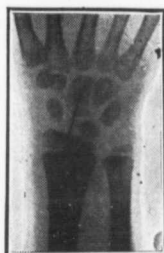

A Needle in Wrist.

The following Surgical and Medical Cases were materially aided in Diagnosis by the X-Ray :—

77 Hip Cases, 290 Chest and Lungs, 65 Foreign Bodies, 320 Dislocations and Fractures, 126 Bone Diseases.

X-Ray Treatments: Ringworm 72, Sarcoma 15.

New apparatus and new methods constantly opening up new fields of investigation in both Medicine and Surgery, and the plant in The Hospital is up to date in every particular.

Please Remit to J. Ross Robertson, Chairman, or Douglas Davidson, Sec.-Treas., Hospital for Sick Children, College St., Toronto.