

pathology, sometimes presenting upon the surface of the body the same appearance in the earlier stages as that seen in ordinary roto-lateral deviation. A recollection of the fact that one is a serious disease to



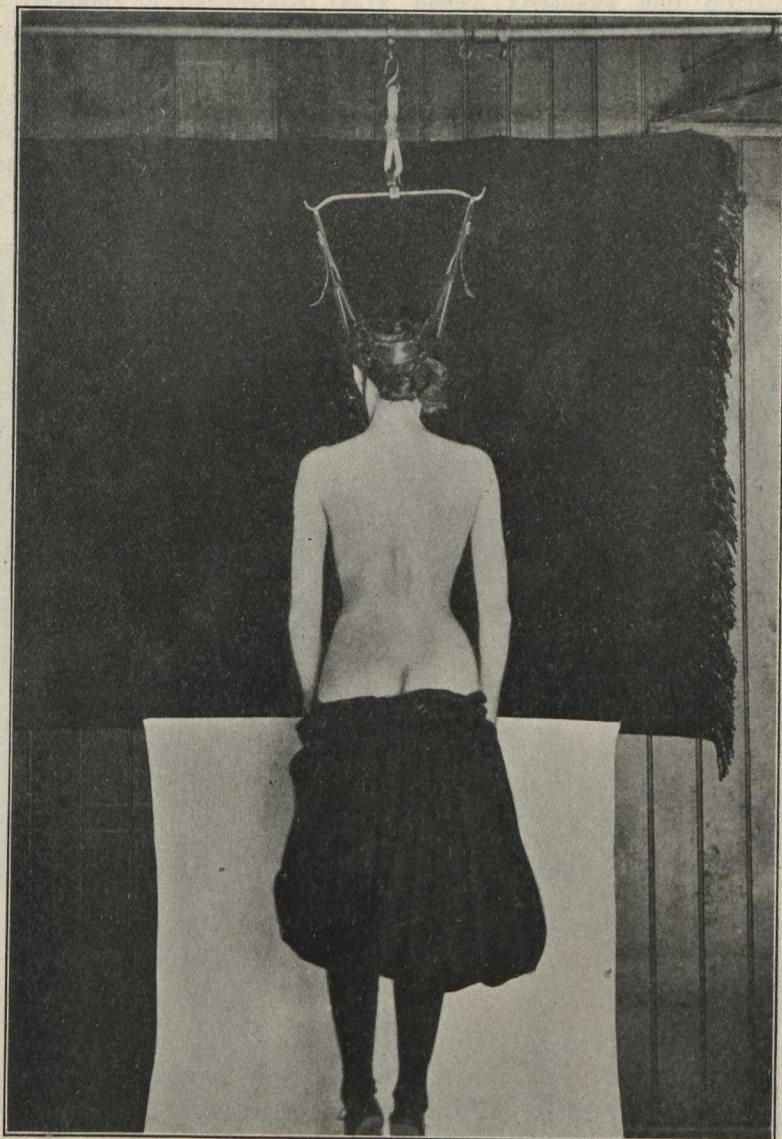

Fig. 2. Showing extension of the spinal column from the head alone.

which the curvature is only incidental and that the other is but a deformity, should emphasize the importance of making a sharp distinction, thus guarding against an error which might prove seriously detrimental.