

diameter
detached

been said
lder with
eserved, a
ne. This
he racket
he longi-
muscular
re to the



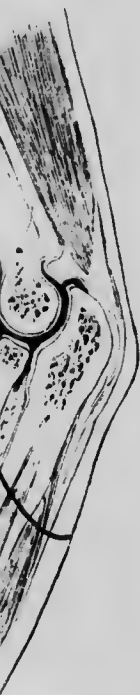

at the elbow-
tion through
Braune.)

jury, or if
to suit the
(Fig. 252)
tter of no
e incision.
y Rose for
remaining

incision) is
the axilla,
lar to that

f the arm,

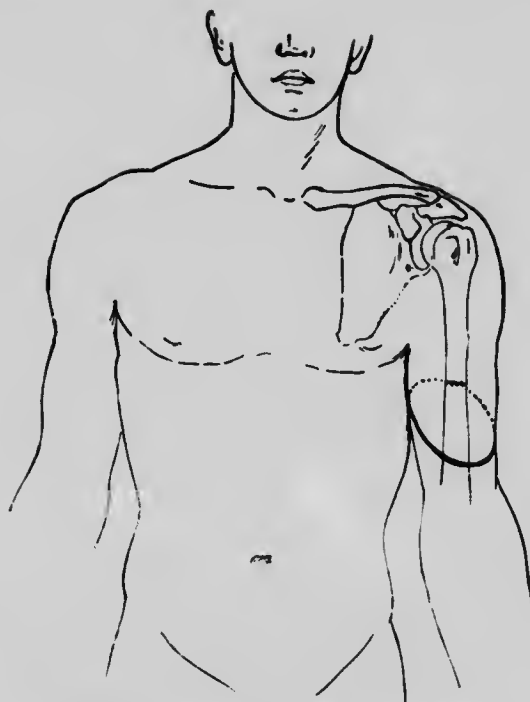

FIG. 250.—Amputation through the upper arm.

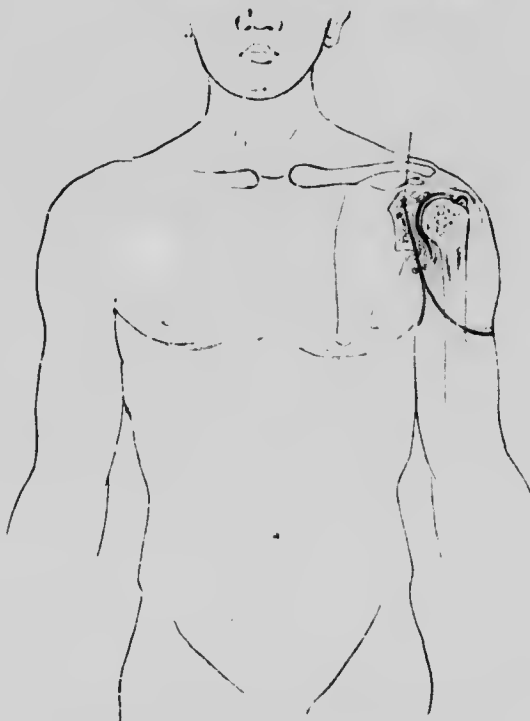

FIG. 251.—Disarticulation at the shoulder-joint.