

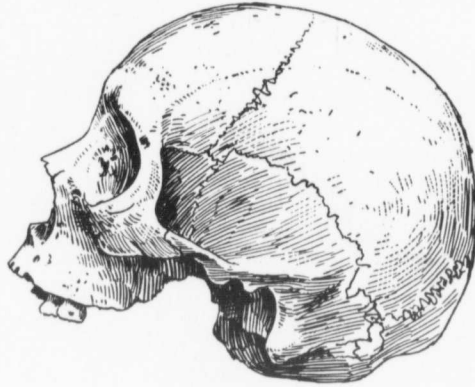


Fig. 98. No. 17.

*Cranioscopy.**Craniometry.*

		Millimetres.
Age, 50.....	1	173
Sex, female	2	134
Sutures, serrations, simple.....	3	139
Pterion, H	4	89
Inion, 1.....	5	104
Artificially lengthened occipital foramen, mid- way between A and E	6	103
Lateral parietes, moderately protuberant.....	7	11
Glabella, absent	8	109
Superciliary ridges, slightly developed.....	9	110
Frontal eminences, absent	10	57
Forehead, straight	11	55
Probola, globular.....	12	279
Sub-iniac curve, on level with the condyles....	13	222
Mastoid processes, small, slender	14	270
Hollow at root of nose, medium	15	492
Inferior border of nares, sharply curved grooves ; right lower than left	16	72
Wormian bones, small one in posterior inferior angle of left parietal bone.....	17	130
	18	52
	19	25
	20	77.4
	21	66.4
	22	85.5
	23	80.3

See page 60 for Key to Measurements.