



Fig. 3.—Stomach of Case No. 2. Note mottled appearance.



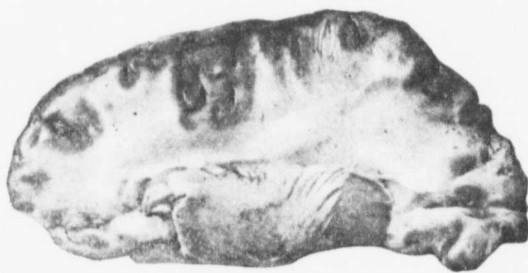

Fig. 5.—Section of brain showing congestion. Case No. 4.