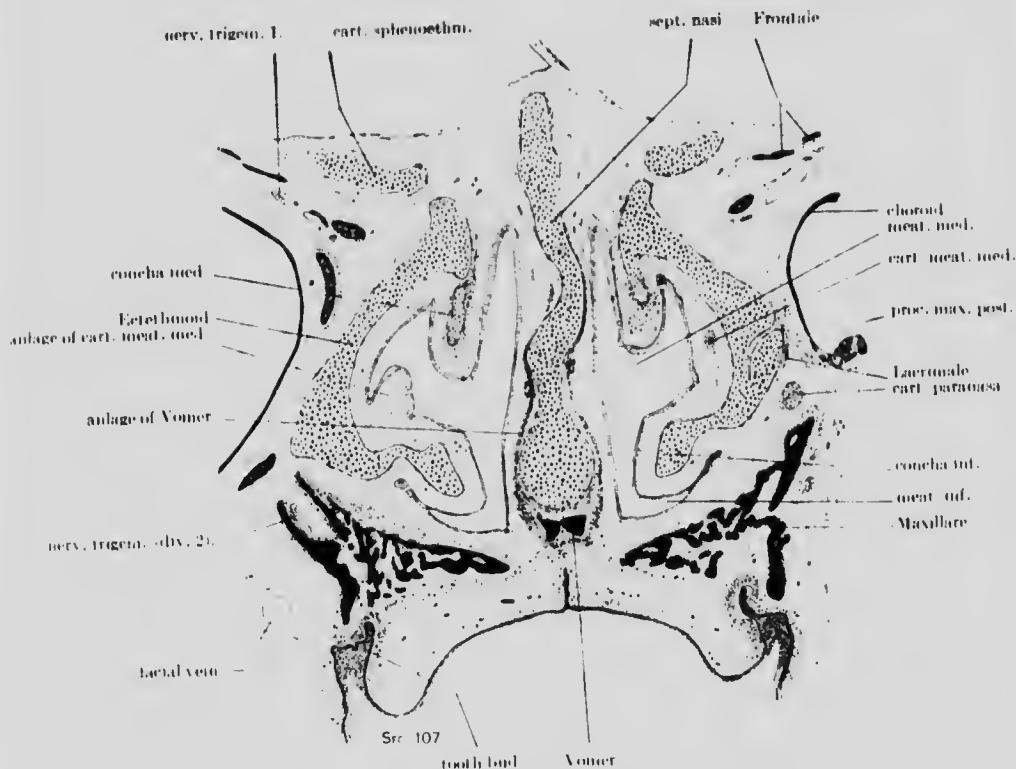




17 Coronal section through ethmoidal region, showing nasal septum, ectethmoid, with attached conchae, cartilago paranasalis, and vomer, maxilla and lacrimal bones.

- AM—Anlage of the maxilla
- CP₁—Cranio-ventral process of medial lamina of anterior Jacobsonian cartilage
- CP₂—Lateral lamina of anterior Jacobsonian cartilage
- CP₃—Body of medial lamina of anterior Jacobsonian cartilage
- CP₄—Caudal process of medial lamina of anterior Jacobsonian cartilage
- CP₅—Dorsal extremity of lamina of medial anterior Jacobsonian cartilage
- Ep—Epithelium of nasal cavity
- J—Organ of Jacobson (right)
- Jd—Duct of left organ of Jacobson
- Jm—Mentus of duct of right organ of Jacobson
- M—Mesethmoid
- MS—"Suspensory membrane" of Fawcett, the anlage of the vomer
- OM—Maxilla
- OV—Vomer
- PV—Ventre-lateral process