



Fig. 115. No. 48.

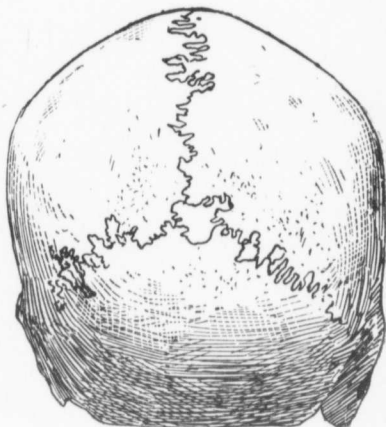

Fig. 116. No. 48.

*Cranioscopy.**Craniometry.*

		Millimetres.
Very heavy.	1	192
Age, 25.....	2	144
Sex, male.....	3	146
Sutures, deep, simple.....	4	96
Pterion, H.....	5	110
Inion, O.....	6	110
Artificially lengthened occipital foramen, E..	7	13
Lateral parietes, full.....	8	112
Glabella, prominent.....	9	138
Superciliary ridges, prominent.....	10	72
Forehead, retreating.....	11	49
Frontal eminences, indistinct.....	12	311
Probola, globular.....	13	224
Sub-iniac curve, on level with condyles.....	14	304
Mastoid processes, short, thick, rough.....	15	528
Hollow at root of nose, deep.....	16	94
Inferior border of nares, shallow curves....	17	138
Wormian bones, os epactal.....	18	55
Vault, dome-like.....	19	28
	20	75.0
	21	66.6
	22	87.2
	23	76.0

See page 60 for Key to Measurements