

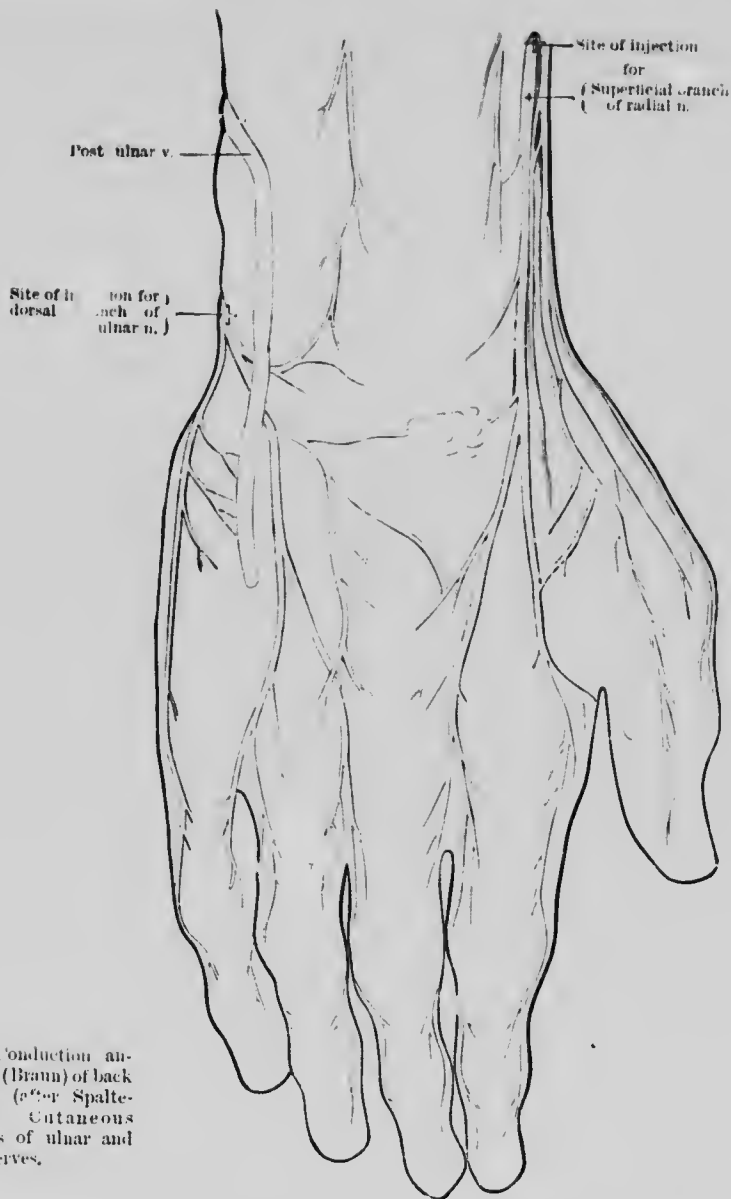


FIG. 7. — Conduction anæsthesia (Braun) of back of hand (after Spalteholz). Cutaneous branches of ulnar and radial nerves.

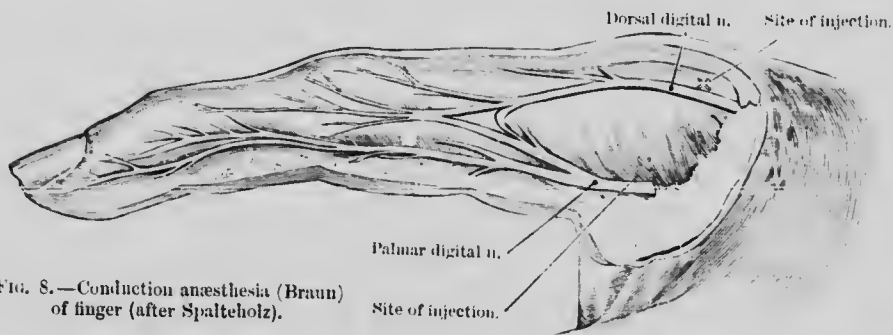

FIG. 8. — Conduction anæsthesia (Braun) of finger (after Spalteholz).