

OUR X-RAY ROOM.

This is an Example of the Good Work we do



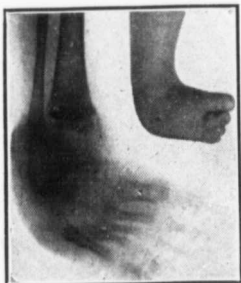

BEFORE



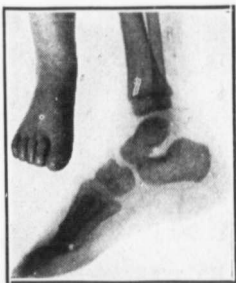

AFTER

Radiographs of Club Foot, Before and After Operation.

The cut on the left shows an X-ray and photo of foot before operation. The cut on the right shows the same after operation. See the deformed foot on the left and the perfect foot on the right. The X-ray is given to show the bones of the foot.



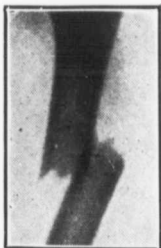

Radiograph of Bone of Upper Arm and Surgical Treatment.



BEFORE

AFTER

THE RECORD OF THE YEAR.

400 photographs, 1,650 sciagraphs, 450 fluroscopic examinations, 105 X-ray treatments, and 125 fractures reduced. Number of patients radiographed:—805 in-patients, 1,310 out-patients, 215 private patients.

You see what we are doing for the Crippled Children of this City and Province. Will You Help us with Your Dollar?