a. Superior
vena
cava.

d. Pulmonary
artery.

f. Narrow
aortic
vestibule.

Fig. 3.



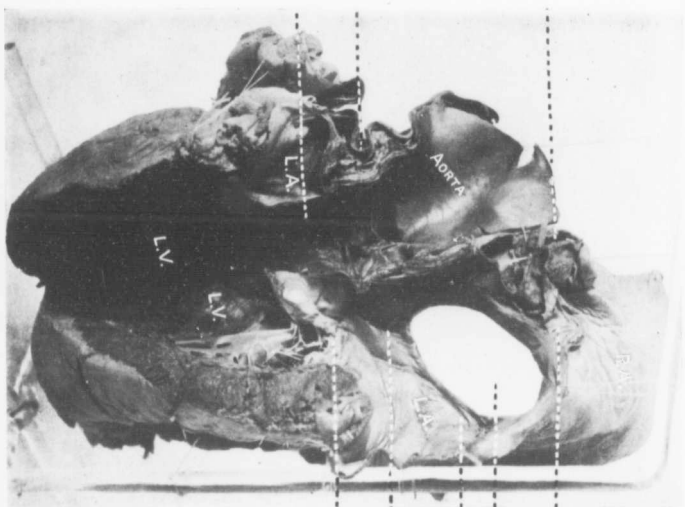

d. Pulmonary
vein.

i. Perfect in
A.S.

c. Closed
foramen
ovale.

b. Defective
interventricular
septum.

j. Mitral
valve.