

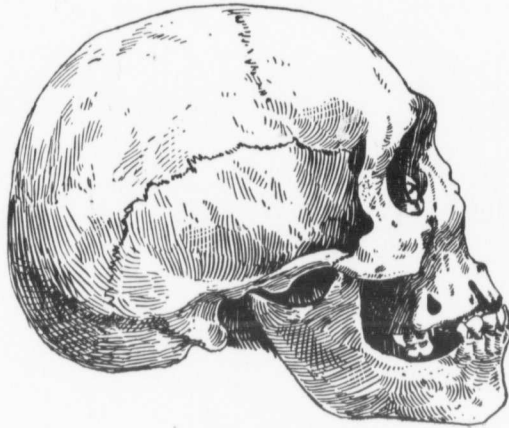


Fig. 108. No. 26.

*Cranioscopy.**Craniometry.*

		Millimetres.
Age, 60.....	1	195
Sex, male	2	133
Sutures, serrations small, obliterated in many places	3	133.5
Pterion, H.	4	94
Inion, O.....	5	96
Artificially lengthened occipital foramen, I....	6	110
Lateral parietes, protuberant.....	7	13
Glabella, large	8	118
Superciliary ridges, well developed	9	129
Frontal eminences, small	10	76
Forehead, retreating	11	45
Mastoid process, broken on both sides	12	305
Median line, elevated in parietal region	13	255
Probola, medium, globular.....	14	275
Sub-iniac curve, does not extend below condyles	15	530
Hollow at root of nose, very shallow	16	92
Inferior border nares, heart shaped	17	144
Wormian bones, a large one 4.2 centimetres long at lambda, two small elongated in left side lambdoid suture, and another small in right lambdoid suture	18	54
	19	26
	20	68.2
	21	70.6
	22	97.9
	23	68.4

See page 60 for Key to Measurements.