

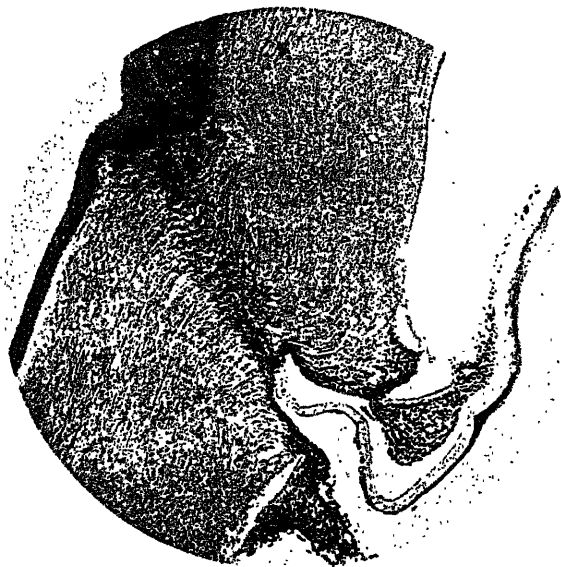


Fig 111. Section of eye removed post mortem. A distinctly weakened globe shown to be due to inclusion of anterior lens capsule. Infiltration of leucocytes in anterior chamber as well as about the base of wound due to the same cause.