foot was used as a fulcrum, and thus extension was gradually continued until the various fibrous bands gave way, and the foot after twelve weeks recovered the normal position, not even requiring the division of the numerous fibrous bands, which contrary to expectation yielded to extension alone.



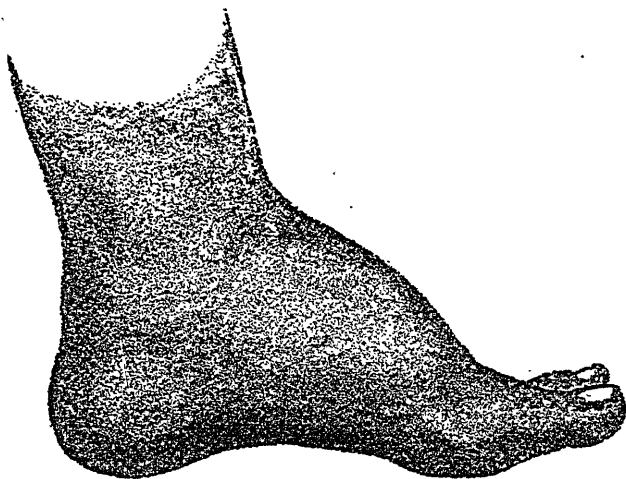

The patient was discharged, and the limb gradually recovered its power, and the foot its strength, so much so, that in three months afterwards he could walk three miles without difficulty, only using a small stick. At present he enjoys excellent health, wears a regularly made boot, and walks perfectly free from any apparent abnormality whatever.

---

*Case of Tumour of the Uterus. Removal with the Ligature.* By THOS. SIMPSON, M. D., Manitowaning.

In looking over my notes lately, it occurred to me that a brief report of this case might interest some of the readers of this Journal, as showing the straits to which surgeons practising in remote and isolated parts of the country, are sometimes driven—as well as from its value as a specimen of disease.

Nov. 27th, 1862. Called to see Mrs. C———a halfbreed, aged 54, the mother of eleven children—the youngest 11 years of age. Found her in bed, emaciated, anæmic, restless and feverish, with quick, small pulse; pain in the abdomen increased by pressure; bearing down and a sense of dragging. Complains of great pain in the vagina. Upon examina-