



Fig. 117. No. 49.



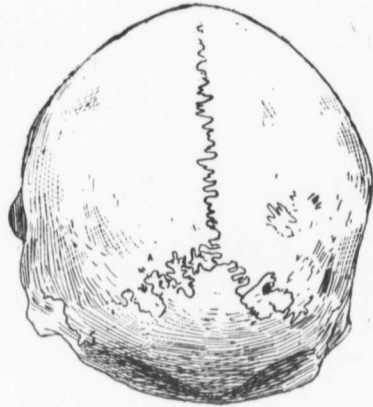

Fig. 118. No. 49.

*Cranioscopy.**Craniometry.*

		Millimetres.
Very heavy.	1	183
Age, 50.....	2	145
Sex, male.....	3	142
Sutures, simple.....	4	98
Pterion, H.....	5	111
Inion, 1.....	6	112
Artificially lengthened occipital foramen, E..	7	9
Lateral parietes, prominent.....	8	120
Glabella, medium.....	9	119
Superciliary ridges, prominent.....	10	73
Frontal eminences, indistinct.....	11	47
Forehead, straight.....	12	298
Probola, slightly protuberant.....	13	234
Sub-iniac curve, does not extend below condyles.	14	281
Mastoid process, thick, rough, pointed.....	15	515
Hollow at root of nose, shallow.....	16	85
Inferior border nares, broad shallow grooves..	17	146
Wormian bones, 4 present, one large in lamb-	18	56
doid suture to right of lambda, one at	19	26
junction of lambdoid and mastoid sutures,	20	79.2
and two small ones in lambdoid suture of	21	67.5
left side.	22	88.2
	23	77.5