

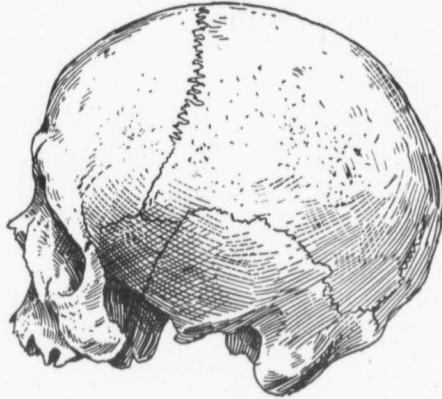


Fig. 92. No. 11.

*Cranioscopy.**Craniometry.*

		Millimetres.
Age, 35-40	1	180
Sex, female	2	140
Sutures, serrations small but not complex.....	3	140
Pterion, H	4	99
Inion, O	5	112
Artificially lengthened occipital foramen E..	6	111
Glabella, absent	7	14
Superciliary arches, small	8	110
Frontal eminences, slightly marked	9	124
Forehead, straight	10	71
Median line, elevated in parietal region.....	11	39
Probola, globular, bulging	12	297
Sub-iniac curve, level with condyles	13	235
Mastoid process, large and very deeply grooved	14	272
posteriorly	15	507
Hollow at root of nose, scarcely any present..	16	67 app.
Inferior border nares, grooves shallow	17	137
	18	49
	19	30
	20	77.7
	21	70.7
	22	88.3
	23	77.7

See page 60 for Key to Measurements.