

Inner Surface of Ribs

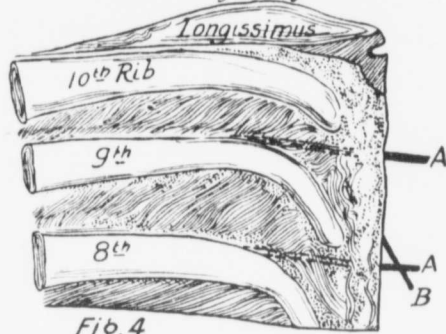

Fig. 4

External Muscles Removed



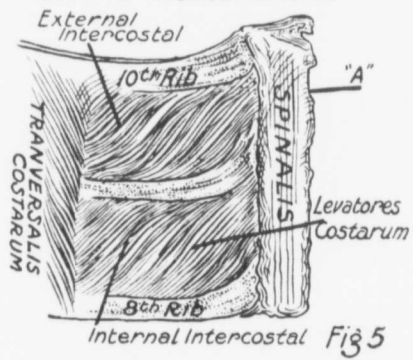

Internal Intercostal Fig 5

Section through Spine

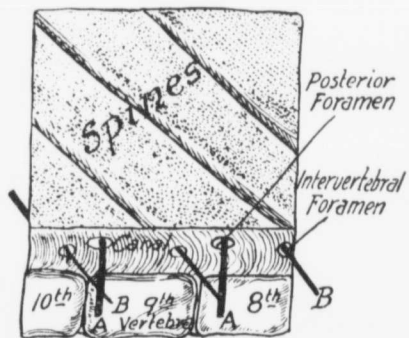

Fig. 6