SURGERY, GYNECOLOGY AND OBSTETRICS

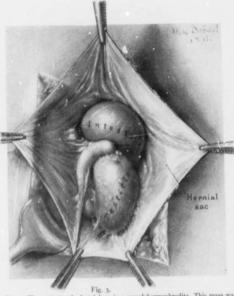

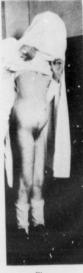

Fig. 4

Fig. 3.

Fig. 3. The contents of a herial sac in a pseudohermaphrodite. This mass was 7 inches long and 3 inches broad. It contained a considerable amount of turbid yellow fluid, a loop of small distended bowel, and the right testice and epididymis. After the hernial ring had been cut, the bowel was reduced, but the testicle and epididymis were so firmly adherent to the sac, as noted in the picture, that it was necessary to remove them.

Fig. 4. Distribution of hair in a pseudohermaphrodite. The healed scar is readily seen. The public hair was well developed and extended upward a short distance above the umbilicus. The photograph does not show this very clearly. The legs were thickly covered with hair conforming closely to that of a male.

Leg (great troch.)	go cm.	o8 cm.	04 cm.	- 1
Circumference of chest .	88.5 cm.	o6 cm.		
On inspiration			88 cm.	
On expiration			84 cm.	,
Width of shoulders	38.5 cm.	42.5 cm.		
Center of			33 cm.	
Humerus			32.5 cm	
Acromian process			32.5 cm.	
Skin measurements.			40.5 cm.	
Width of waist	21 cm.	24 cm.	27 cm.	
Circum. of waist			74 cm.	
Width of hips at crest of				
ilium		38 cm.	31 cm	
Width at level of great				
trochanter	34 cm.	38 cm.	32 cm.	
Pelvis between anterior				
superior spines	26.5 cm.	29.5 cm.	27 cm.	
Between post. sup.				
spines	12 cm.	13.5 cm.	11 cm.	
1 Angle with central skin f	old goo (sacra	al triangle).		

to that of a maio.			
Nipples (center to cen-			
ter)	23.5 cm.	26 cm.	21 cm.
Nipple to umbilicus			28 cm.
Sym. to spinous process			
of 5th lumbar vertebra			23.5 cm
Arm			
Length of humerus			
(axis of joints)			29 cm.
Length of forearm			
(axis of joints)		****	29 cm.
Length of hand			20 cm.
Circumf. of humerus.			27 cm.
Circumf, of forearm			25 cm.
Leg			
Length of thigh			
(axis of joint)			44 cm.
Length of thigh from			
ant. sup. sp. to bot-			
tom of knee-cap			51 cm.
Length of leg			44 cm.
rentern or reference			